Is there correlation between alveolar and systemic bone density?

Paula Cabrini Scheibel¹, Adilson Luiz Ramos², Lilian Cristina Vessoni Iwaki²

Objective: The present study assessed the correlation between maxillomandibular alveolar bone density and systemic bone mineral density (BMD).

Methods: Dual-energy X-ray absorptiometry of the anterior and posterior maxillomandibular alveolar bone, of the standard sites for the measurement of BMD (lumbar spine and femur) and the third cervical vertebra was performed on 23 middle-aged women. Periapical radiographs were also obtained, with an aluminum step-wedge as reference for the digital reading of apical bone density of the upper incisors.

Results: Spearman's correlations coefficients revealed that density in the apical region was correlated with that of the femoral neck (r = 0.433; p < 0.05); BMDs of the posterior regions of the mandible and maxilla were significantly correlated with that of the cervical vertebra (r = 0.554, p ≤ 0.01 and r = 0.423, p ≤ 0.05 , respectively); and the anterior maxilla was correlated with the posterior mandible (r = 0.488, p ≤ 0.05).

Conclusion: Bone density of the maxillary alveolar bone was significantly correlated with that of the femoral neck. Among the bone densities of the alveolar regions, only the anterior maxilla and the posterior mandible were significantly correlated. The findings suggested that bone densitometry might be individually and locally evaluated.

Keywords: Bone density. Dental radiography. Densitometry.

» The patients displayed in this article previously approved the use of their facial and intraoral photographs.

¹MSc in Integrated Dentistry, State University of Maringá.

²Associate Professor, State University of Maringá.

How to cite this article: Scheibel PC, Ramos AL, Iwaki LCV. Is there correlation between alveolar and systemic bone density? Dental Press J Orthod. 2013 Sept-Oct;18(5):78-83.

Submitted: June 22, 2011 - Revised and accepted: November 08, 2011

» The authors report no commercial, proprietary or financial interest in the products or companies described in this article.

Contact address: Paula Cabrini Scheibel Av. Dr Luiz Teixeira Mendes, 2266 - Maringá/PR, Brazil CEP: 87015-001 - E-mail: pscheibel13@gmail.com

INTRODUCTION

In Dentistry, it is necessary to discuss variations in maxillomandibular bone mass and different responses to dental procedures, such as tooth movement, implant placement and periodontal treatment.¹⁻¹³ Research on this issue has mainly focused on healthy adults as well as on those presenting systemic conditions, such as osteoporosis; because such individuals have increasingly sought dental treatment in recent years. Despite the existence of a gold standard for assessing systemic bone loss (densitometry), no normative values have been defined for the maxilla and mandible. Moreover, divergent results have been found regarding correlations between systemic (spine, femur and radius) and maxillomandibular bone mass.

A number of studies have concluded that assessing some morphological patterns observed in dental radiographs — such as mandibular cortical thickness, trabecular pattern, cortical index and optical density — is a promising method that can contribute to the diagnosis of osteoporosis.^{6,14-19} In a literature review, Hildebolt²⁰ reports a possible association between osteoporosis and maxillary bone loss, although not all studies have found such an association. Tanaka et al.¹³ conducted histomorphometric analyses of trabecular structural changes in the mandibular alveolar bone of ovariectomized rats and concluded that osteoporotic changes caused by estrogen deficiency and the significant increase in intratrabecular spaces may accelerate the destruction of alveolar bone, leading to tooth loss, especially in older women affected by periodontal disease. However, Miyauchi¹¹ found no statistically significant differences in densities between premenopausal and postmenopausal women affected by periodontal disease.

The orthodontic community is also concerned about probable biological differences in response to tooth movement. A number of studies have addressed the effects of hormonal imbalance on bone metabolism and its influence on tooth movement, while others have investigated the consequences of administrating particular chemical substances.²¹ The rate of alveolar bone remodeling increases in rats with induced osteoporosis, which could enhance tooth movement.^{1,2} These findings corroborate faster tooth movement found in dogs with high bone turnover induced by secondary nutritional hyperparathyroidism, and rabbits submitted to osteoporosis induced by the administration of corticosteroids.^{22,23}

Considering the small number of studies and the divergent results regarding this topic, the aim of the present study was to assess correlations in bone mineral density (BMD) between the maxillomandibular alveolar bone and the apical region of the upper central incisors, femur, lumbar spine and cervical spine.

MATERIALS AND METHODS

The sample comprised 23 women aged between 32.6 and 48.3 years (mean= 40.2 years). Inclusion criteria were: a signed informed consent, presence of most teeth in the dental arch, no previous orthodontic

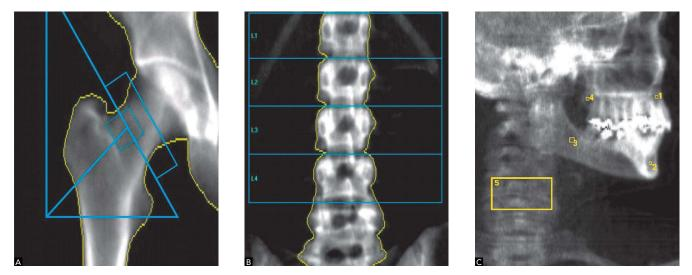

Figure 1 - Regions of interest in: A) femur and B) lumbar spine. C) Regions of interest in alveolar bone apical to upper central incisors (1); alveolar bone between cortical plates of mandibular symphysis (2); alveolar bone distal to mandibular second molar (3); alveolar bone distal to maxillary second molar (4); and third cervical vertebra (5).

treatment, no history of osteoporosis and hyperparathyroidism. All procedures were approved by the Ethics Committee of the State University of Maringá.

The subjects were submitted to dual-energy X-ray absorptiometry (DXA) performed by a Lunar 2003 X-ray bone densitometer (Prodigy 8743, Lunar, GE Medical Systems). Densitometric readings were obtained for the following regions: total hip (TH), femoral neck (FN), first to fourth lumbar vertebrae (L1–L4), third cervical vertebra (C3), alveolar bone distal to the mandibular second molar (PMd), alveolar bone between the cortical plates of the mandibular symphysis (AMd), alveolar bone apical to the upper central incisors (AMx) and alveolar bone distal to the maxillary second molar (PMx) (Fig 1). These values were determined based on the amount of calcium hydroxyapatite in grams per square centimeter (g/cm²).

The femoral and lumbar exams followed an internationally recognized standard protocol. BMD of the third cervical vertebra and the maxillomandibular regions was determined with the individual in ventral decubitus and the left face over the equipment table, so that the X-ray beam was perpendicular to the sagittal plane.^{6,24}

Periapical radiographs of the upper incisors were taken using X-ray equipment (RX Timex 70 C, Gnatus, Ribeirão Preto, SP, Brazil) operating with 70 kVp, 7 mA and a 0.25-second exposure time. A five-step 2 x 20 x 3.5 mm aluminum wedge (Al step-edge) was attached to the apical region perpendicular to the film (Agfa Dentus M2 "Comfort"). Kodak developing and fixing solutions (Kodak Brazil, Commerce and Industry Ltda, São

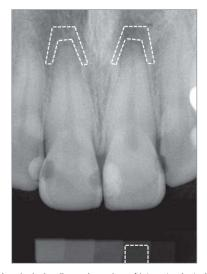

Figure 2 - Scanned periapical radiograph; region of interest selected in apical region of upper central incisors and on second step of aluminum step-edge (assessed using Adobe Photoshop CS2 software histogram tool).

José dos Campos, SP, Brazil) were used to process the radiographs. The radiographic film was processed manually using the time-temperature method. Development time was determined by a table after verifying the liquid temperature (2 minutes in developer with temperature between 20 and 26°C). Intermediate washing was standardized at 30 seconds and fixing time was standardized at 10 minutes.²⁵ Radiographic images were digitized using a scanner with resolution of 400 ppi (ArtixScan 18000F, Microtek, São Paulo, SP, Brazil).

Employing the histogram tool of Photoshop CS3 software (Adobe System, California, USA), a trapezoidal region of interest (ROI) was outlined in the alveolar bone surrounding the apical region of the upper central incisors to estimate optical density, expressed in grey level values. The lightest area on the film was represented by a pixel intensity value of 256, while the black areas were represented by 0. Each ROI consisted of approximately 2000 pixels. This dimension was used to aid in the selection of the trabecular alveolar bone, avoiding the tooth root, lamina dura, nasal spine and other structures. The digital reading of each step was performed by selecting a rectangular ROI of approximately 2500 pixels (Fig 2). Using the optical densities of the aluminum steps, the mean optical density of the bone between both central incisors could be transformed into aluminum equivalent millimeters (mmEq/Al) to obtain an indication of the anterior maxillary alveolar bone mass (UI_mmEq/Al).

All measurements were determined twice by the same examiner with a 15-day interval between readings. Intraexaminer reliability was statistically analyzed by establishing the difference between duplicate measurements on the densitometric and radiographic images of each patient. The error of the method was calculated using Dahlberg's formula:

Se =
$$\sqrt{\frac{\sum d^2}{2n}}$$

In which *d* is the difference between pairs of measurements and *n* is the number of pairs of measurements.¹⁵ Student's t-test was also employed: UI_grey level (p = 0.96); 1st step grey level (p = 0.92); 2nd step grey level (p = 0.95); 3rd step grey level (p = 0.94); 4th step grey level (p = 0.97); and 5th step grey level (p = 0.93). Although no statistically significant differences were found between the first and second measurements, the mean of each region was used in the subsequent statistical tests in order to minimize the random error. The examiner

carrying out the bone measurements was unaware of the identification of each volunteer.

Statistical analysis

Spearman's correlation test was applied to all variables (TH, FN, L1-L4, C3, PMd, AMd, AMx, PMx and UI). This non-parametric test was chosen due to the small sample size and the unusual distribution of data, as determined by the Shapiro-Wilk and Kolmogorov-Smirnov tests. Analyses were carried out using Microsoft Office Excel 2007 (Microsoft, USA) and SPSS 10.0 (SPSS Inc., Chicago, IL, USA) softwares.

RESULTS

Table 1 displays both mean and standard deviation concerning the participants' age, densitometry values of the eight regions assessed by DXA (total hip, femoral neck, lumbar spine, cervical vertebra, alveolar bone of posterior and anterior maxilla and mandible regions) and the digital densities of the alveolar process of the upper incisors apical region.

Table 2 displays the correlation matrix for the densitometric values of all regions assessed (TH, FN, L1-L4, C3, PMd, AMd, AMx, PMx and UI). Statistically significant correlation was found between UI and FN (r = 0.433; p < 0.05).

DISCUSSION

The present investigation found a correlation between systemic BMD and alveolar bone mass assessed in periapical radiographs and determined in mmEq/Al, which corroborates previous studies.^{15,19,26,27}

As trabecular bone is more susceptible to mineral loss,²⁸ assessing regions with a greater amount of this type of bone is important to understand the relationship between systemic bone and oral status.²⁶ The mandible is a predominantly cortical bone and should, therefore, be compared with other cortical bones, such as the femur and forearm bones. Similarly, the maxilla is a predominantly trabecular bone and should be compared to the spine and the femur neck.²⁹ In a 10-year follow-up study, changes in the mandibular bone were correlated with changes in BMD of the forearm bones.¹⁹ Moreover, BMD of the anterior region of the maxilla was correlated with that of the lumbar spine (r = 0.6; p < 0.05).³⁰ In the present study, a significant correlation was found between the femoral neck and the alveolar bone of the upper central incisors apical region (r = 0.433; p < 0.05). Klemetti et al ³¹ found a correlation between BMD of the layers of the mandibular cortex distal to the mental foramen (as determined by quantitative computed tomography) and BMD of the femoral neck and lumbar spine; however, there was no correlation with trabecular portions of the mandible.

Subjects n = 23	Age (years)	L1-L4 (g/cm²)	TH (g/cm²)	FN (g/cm²)	C3 (g/cm²)	PMd (g/cm²)	AMd (g/cm²)	AMx (g/cm²)	PMx (g/cm²)	UI (mmEq/AI)
Mean	40.2	1.160	0.966	0.957	0.871	0.958	1.458	1.401	1.009	3.49
SD	5.4	0.093	0.075	0.095	0.135	0.374	0.317	0.342	0.334	1.309

L1-L4= 1st to 4th lumbar vertebrae. TH = Total hip. FN= Femoral neck. C3= 3^{rd} cervical vertebra. PMd = Alveolar bone distal to mandibular second molar. AMd = Alveolar bone between cortical plates of mandibular symphysis. PMx = Alveolar bone distal to maxillary second molar. UI = Alveolar bone of upper central incisors apical region.

Site	L1-L4	TH	FN	C3	PMd	AMd	AMx	PMx	UI
		in in	FN	63	РМи	Ами	АМХ	РМА	01
L1-L4	1								
TH	**0.5443	1							
FN	*0.4905	***0.7761	1						
C3	***0.6555	**0.5527	**0.5447	1					
PMd	0.2294	0.3403	0.2972	0.3955	1				
AMd	0.0416	-0.1547	-0.2773	-0.1075	-0.1988	1			
AMx	0.0056	-0.0434	0.1758	0.2925	*0.4085	-0.2633	1		
PMx	0.1966	0.068	0.1688	*0.4664	0.2245	0.2086	0.2406	1	
UI	-0.202	0.2776	*0.4329	0.0787	0.2105	-0.0169	0.2997	0.154	1

Table 2 - Correlation matrix of densitometric values of TH, FN, C3, L1-L4, PMd, AMd, PMx, AMx and UI; Spearman's test (r).

Significant correlation: *P ≤ 0.05, ***P ≤ 0.001.

In the present study, significant correlations were found between BMD of the third cervical vertebra, the systemic BMD (total hip, femoral neck and lumbar spine) and the BMD of the posterior alveolar region of the maxilla (r = 0.466; p \leq 0.05). These data corroborates a previous study carried out by our research group, in which a significant correlation was found between the third cervical vertebra and total hip (r = 0.63; p \leq 0.001).³² The few previous studies that have assessed BMD of the cervical spine have found either a weak or no correlation with that of the mandible.^{32,33}

Southard et al.²⁶ found that BMD of the maxillary alveolar process was correlated with that of the lumbar spine (r = 0.53; $p \le 0.001$) and total hip (r = 0.39; p =0.01). Conversely, in the present study, BMD of the maxillary alveolar process was correlated with that of the femoral neck (r = 0.433; p < 0.05). Neither study found a correlation between mandibular and systemic BMD. The cited authors also report a correlation between BMD of the maxilla and mandible (r = 0.57; $p \leq 0.001$). The present study found a correlation between BMD of the anterior maxilla and posterior mandible (r = 0.488; p < 0.05). The divergent results may be partially explained by methodological differences in obtaining maxillary densitometry values. In the present study, periapical radiographs were taken at the upper incisor region, only; while the maxillomandibular regions (PMd, AMd, AMx, and PMx) were assessed by DXA. In the study carried out by Southard et al,²⁶ BMD of both the maxilla and mandible was assessed using periapical radiographs of the anterior regions and interproximal of the posterior regions. Moreover, the mean values obtained from the available interproximal regions (mesial to second molar) of the maxilla and the mandible were analyzed. According to Lindh et al,³⁰ although anterior maxillary bone density and systemic bone density may be similar, further studies are required to investigate this relation.

Corten et al²⁴ found a 0.5% and 3% coefficient of variation for *ex vivo* and *in vivo* mandibular densitometric measurements, respectively, using DXA.²⁵ The authors stated that improvements may be obtained by repeating the measurements, as X-ray exposure is low. However, von Wowern³⁴ found high precision using DXA on both the mandible and the maxilla. Periapical radiographs allow the selection of a ROI with more precision than DXA, favoring the selection of trabecular alveolar bone while avoiding the crest, lamina dura, tooth root and other structures. However, neither method enables the distinction between cortical and trabecular bones, which is achieved through computed tomography. Therefore, studies assessing bone density for placing implants^{8,30} or orthodontic mini-implants³⁵ have used tomography.

Among the maxillomandibular regions, only AMx and PMd were correlated, which corroborates the conclusion that the BMD of one site does not necessarily reflect the BMD of another site.^{6,8,30} The highest densitometric value was for AMd (1.458 g/cm²) followed by AMx (1.401 g/cm²), PMx (1.008 g/cm²) and PMd (0.958 g/cm²). In a study involving computed tomography, Oliveira et al⁸ also found higher BMD measurements for the anterior mandibular region, followed by the anterior maxilla, posterior mandible and posterior maxilla.

A more detailed study concerning computed tomography³⁵ has demonstrated that bone density tends to decrease as depth increases, particularly in the posterior area. Mean bone density demonstrated a progressive increase from the posterior to anterior region, except for the mandibular buccal side, for which no significant differences were found. A comparison of mean bone densities between buccal and lingual sides revealed that the lingual side of the mandible had higher values in the anterior area and lower values in the posterior area. On the other hand, no distinct differences were found between buccal and lingual sides of the maxilla. Additionally, a comparison of the mean bone densities between the maxilla and mandible revealed higher values in the latter, with more significant differences on the buccal side of the posterior region. The authors concluded that differences in bone density, in accordance with depth and area, should be considered when selecting and placing mini-implants for orthodontic anchorage.

Although a number of studies have reported a correlation between maxillomandibular alveolar bone mass and systemic BMD (lumbar spine, total femur, femoral neck and radius), differences are found among the methods employed and the specific correlations of the regions assessed. Therefore, further studies are required for establishing a standard method with normative alveolar densitometric values in order to determine these correlations.

CONCLUSION

Based on the results of the present study, the following conclusions can be drawn:

» Bone density of the maxillary alveolar bone was correlated with that of the femoral neck.

» Among the bone densities of the alveolar regions, only the anterior maxilla (AMx) and posterior mandible (PMd) were significantly correlated.

The present findings suggest that alveolar bone densitometry might be individually and locally assessed.

REFERENCES

- Goldie RS, King GJ. Root resorption and tooth movement in orthodontically treated, calcium-deficient, and lactating rats. Am J Orthod Dentofac Orthop. 1984;85(5):424-30.
- Verna C, Dalstra M, Melsen B. The rate and the type of orthodontic tooth movement is influenced by bone turnover in a rat model. Eur J Orthod. 2000;22:343-52.
- Kaley J, Phillips C. Factors related to root resorption in edgewise practice. Angle Orthod. 1991;61(2):125-32.
- Horiuchi A, Hotokezaka H, Kobayashi K. Correlation between cortical plate proximity and apical root resorption. Am J Orthod Dentofacial Orthop. 1998;114(3):311-8.
- Otis LL, Hong JSH, Tuncay OC. Bone structure effect on root resorption. Orthod Craniofacial Res. 2004;7(3):165-77.
- Devlin H, Horner K, Ledgerton D. A comparison of maxillary and mandibular bone mineral densities. J Prosthet Dent. 1998;79(3):323-27.
- Choël L, Duboeuf F, Bourgeois D, Briguet A Lissac M. Trabecular alveolar bone in the human mandible: a dual-energy x-ray absorptiometry study. Oral Surg Oral Med Oral Pathol Oral Radiol Endod. 2003;95(3):364-70.
- Oliveira RCG, Leles CR, Normanha MD, Lindh C, Ribeiro-Rotta RF. Assessments of trabecular bone density at implant sites on CT images. Oral Surg Oral Med Oral Pathol Oral Radiol Endod. 2008;105(2):231-8.
- Lindh C, Petersson A, Rohlin M. Assessment of the trabecular pattern before endosseous implant treatment: Diagnostic outcome of periapical radiography in the mandible. Oral Surg Oral Med Oral Pathol Oral Radiol Endod. 1996;82(3):335-43.
- Verhoeven JW, Ruijter J, Cune MS, Terlou M. Oblique lateral cephalometric radiographs of the mandible in implantology: usefulness and reproducibility of the technique in quantitative densitometric measurements of the mandible in vivo. Clin Oral Implants Res. 2000;11(5):476-86.
- Miyauchi FM. Densidade óssea alveolar em mulheres com periodontite na pré- e pós-menopausa (dissertação). Piracicaba (SP): Universidade Estadual de Campinas; 2004 [Acesso 27 fev 2009]. Disponível em: http://libdigi.unicamp.br.
- Jagelaviciene E, Kubilius R. The relationship between general osteoporosis of the organism and periodontal diseases. Medicina (Kaunas) 2006 [Access 2009 feb 27];42(8):613-8. Available from: http://medicina.kmu.lt.
- Tanaka M, Ejiri S, Toyooka E, Kohno S, Ozawa H. Effects of ovariectomy on trabecular structures of rat alveolar bone. J Periodont Res. 2002;37(2):161-5.
- Lee BD, White SC. Age and trabecular features of alveolar bone associated with osteoporosis. Oral Surg Oral Med Oral Pathol Oral Radiol Endod. 2005;100(1):92-8.
- Jonasson G, Jonasson L, Kiliaridis S. Changes in radiographic characteristics of the mandibular alveolar process in dentate women with varying bone mineral density: a 5-year prospective study. Bone .2006;38(5):714-21.
- Tosoni GM, Lurie AG, Cowan AE, Burleson JA, Farmington CT. Pixel intensity and fractal analyses: detecting osteoporosis in perimenopausal and postmenopausal women by using digital panoramic images. Oral Surg Oral Med Oral Pathol Oral Radiol Endod. 2006;102(2):235-41.
- Yaşar F, Akgünlü F. The differences in panoramic mandibular indices and fractal dimension between patients with and without spinal osteoporosis. Dentomaxillofac Radiol. 2006;35(1):1-9.

- Lindh C, Horner K, Jonasson G, Olsson P, Rohlin M, Jacobs R, et al. The use of visual assessment of dental radiographs for identifying women at risk of having osteoporosis: the OSTEODENT project. Oral Surg Oral Med Oral Pathol Oral Radiol Endod. 2008;106(2):285-93.
- Jonasson G. Bone mass and trabecular pattern in the mandible as an indicator of skeletal osteopenia: a 10-year follow-up study. Oral Surg Oral Med Oral Pathol Oral Radiol Endod. 2009;108(2):284-91.
- Hildebolt CF. Osteoporosis and oral bone loss. Dentomaxillofac Radiol 1997;26(1):3-15.
- Oliveira DD, Bolognese AM, Souza MMG. Selective alveolar corticotomy to assist orthodontic tooth movement. Rev Clin Ortod Dental Press. 2007;6(3):66-72.
- Midgett RJ, Shaye R, Fruge JF. The effect of altered bone metabolism on orthodontic tooth movement. Am J Orthod Dentofac Orthop. 1981;80(3):256-62.
- Ashcraft MB, Southard KA, Tolley EA. The effect of corticosteroid induced osteoporosis on orthodontic tooth movement. Am J Orthod Dentofac Orthop. 1992;102(4):310-9.
- Corten, FG, van't Hof MA, Buijs WCAM, Hoppenbrouwers P, Kalk W, Corstens FHM. Measurement of mandibular bone density ex vivo and in vivo by dualenergy X-ray absorptiometry. Arch Oral Biol. 1993;38(3):215-9.
- Rosa JE. Considerations about radiographic processing. Rev Catar Odont. 1975;2:29-36.
- Southard KA, Southard TE, Schlechte JA, Meis PA. The relationship between the density of the alveolar processes and that of post-cranial bone. J Dent Res. 2000;79(4):964-9.
- Jonasson G, Bankvall G, Kiliaridis S. Estimation of skeletal bone mineral density by means of the trabecular pattern of the alveolar bone, its interdental thickness, and the bone mass of the mandible. Oral Surg Oral Med Oral Pathol Oral Radiol Endod. 2001;92(3):346-52.
- Cummings SR, Bates D, Black DM. Clinical use of bone densitometry: scientific review. JAMA. 2002;288(15):1889-99.
- Jonasson G, Kiliaridis S. The association between the masseter muscle, the mandibular alveolar bone mass and thickness in dentate women. Arch Oral Biol. 2004;49(12):1001-6.
- Lindh C, Obrant K, Petersson A. Maxillary bone mineral density and its relationship to the bone mineral density of the lumbar spine and hip. Oral Surg Oral Med Oral Pathol Oral Radiol Endod. 2004;98(1):102-9.
- Klemetti E, Vainio P, Lassila V, Alhava E. Cortical bone mineral density in the mandible and osteoporosis status in postmenopausal women. Scand J Dent Res. 1993;101(4):219-23.
- Scheibel PC, Albino CC, Matheus PD, Ramos AL. Correlação entre a densidade óssea mandibular, femural, lombar e cervical. Dental Press J Orthod. 2009;14(4):111-22.
- Celenk C, Celenk P. Relationship of mandibular and cervical vertebral bone density using computed tomography. Dentomaxillofac Radiol. 2008;37(1):47-51.
- 34. von Wowern N. In vivo measurement of bone mineral content of mandibles by dual-photon absorptiometry. Scand J Dent Res. 1985;93(2):162-8.
- Choi J, Park C, Yi S, Lim H, Hwang H. Bone density measurement in interdental areas with simulated placement of orthodontic miniscrew implants. Am J Orthod Dentofacial Orthop. 2009;136(6):766.e1-12.