# Immediate periodontal bone plate changes induced by rapid maxillary expansion in the early mixed dentition: CT findings

Daniela Gamba Garib<sup>1</sup>, Maria Helena Ocké Menezes<sup>2</sup>, Omar Gabriel da Silva Filho<sup>3</sup>, Patricia Bittencourt Dutra dos Santos<sup>4</sup>

**DOI:** http://dx.doi.org/10.1590/2176-9451.19.3.036-043.oar

**Objective:** This study aimed at evaluating buccal and lingual bone plate changes caused by rapid maxillary expansion (RME) in the mixed dentition by means of computed tomography (CT).

**Methods:** The sample comprised spiral CT exams taken from 22 mixed dentition patients from 6 to 9 years of age (mean age of 8.1 years) presenting constricted maxillary arch treated with Haas-type expanders. Patients were submitted to spiral CT scan before expansion and after the screw activation period with a 30-day interval between T1 and T2. Multiplanar reconstruction was used to measure buccal and lingual bone plate thickness and buccal bone crest level of maxillary posterior deciduous and permanent teeth. Changes induced by expansion were evaluated using paired t test (p < 0.05).

**Results:** Thickness of buccal and lingual bone plates of posterior teeth remained unchanged during the expansion period, except for deciduous second molars which showed a slight reduction in bone thickness at the distal region of its buccal aspect. Buccal bone dehiscences were not observed in the supporting teeth after expansion.

**Conclusion:** RME performed in mixed dentition did not produce immediate undesirable effects on periodontal bone tissues.

Keywords: Palatal expansion technique. Periodontium. Spiral computed tomography.

» Patients displayed in this article previously approved the use of their facial and intraoral photographs.

Submitted: April 10, 2012 - Revised and accepted: August 30, 2012

Contact address: Daniela Gamba Garib Faculdade de Odontologia de Bauru – Al. Octávio Pinheiro de Brisola 9-75 CEP: 17.012-901 – Bauru/SP – Brazil — E-mail: dgarib@uol.com.br

**How to cite this article**: Garib DG, Menezes MHO, Silva Filho OG, Santos PBD. Immediate periodontal bone plate changes induced by rapid maxillary expansion in the early mixed dentition: CT findings. Dental Press J Orthod. 2014 May-June;19(3):36-43. DOI: http://dx.doi.org/10.1590/2176-9451.19.3.036-043.oar

<sup>&</sup>lt;sup>1</sup>Full professor, School of Dentistry — University of São Paulo/Bauru.(FOB-LISD)

<sup>&</sup>lt;sup>2</sup>MSc in Orthodontics, University São Paulo, UNICID.

<sup>&</sup>lt;sup>3</sup>MSc in Orthodontics, São Paulo State University (UNESP).

<sup>&</sup>lt;sup>4</sup>PhD resident in Applied Dental Sciences (FOB-USP).

<sup>»</sup> The authors report no commercial, proprietary or financial interest in the products or companies described in this article.

# INTRODUCTION

During rapid maxillary expansion, orthopedic effect is produced by midpalatal suture splitting. Additionally, a dental effect characterized by buccal movement of supporting teeth is also produced. 19-22,27,33 As a result, maxillary posterior teeth are buccally displaced by an association of inclination and translation. The literature evinces that buccal tooth movement is associated with the occurrence of bone dehiscences. Engelking and Zachrisson,<sup>15</sup> Steiner et al,<sup>28</sup> Thilander et al<sup>29</sup> and Wennströn et al<sup>32</sup> conducted animal investigations and demonstrated that buccal tooth movement with mild forces increases the distance between the cementoenamel junction and the buccal alveolar crest. Wehrbein et al<sup>31</sup> reached a similar conclusion when conducting a cadaver study. Buccolingual tooth movement seems to occur through the alveolar bone and not along the bone. It leads to bone dehiscences in the short-term<sup>15,28,29,31,32</sup> and to gingival recession in the long-term. 1-4

Recent studies conducted with CT have shown apical migration of buccal alveolar crest of posterior teeth after RME is performed in permanent dentition patients. 18,25 By means of CT methodology, Garib et al 18 assessed a sample of eight female adolescents before RME and after the removal of the expander following a 3-month retention period. The authors concluded that RME induced bone dehiscences on the buccal aspect of supporting teeth (first premolars and first molars), especially in subjects who initially presented thinner buccal bone plate. Rungcharassaeng et al<sup>25</sup> found similar results in a sample of thirty consecutive RME patients with a mean age of 13.8 years. Their findings included buccal bone loss in both horizontal and vertical dimensions for all posterior teeth after expansion, and displayed a significant correlation with age, amount of expansion and initial buccal bone thickness. Ballanti et al<sup>8</sup> observed, at the end of the active expansion phase, a significant decrease of buccal bone plate thickness of permanent maxillary first molars in a sample of 17 prepubertal patients with a mean age of 11.2 years. However, a tendency for partial recovery was found six months after expansion.

Buccal bone changes produced by rapid maxillary expansion in the permanent dentition raise the question about the periodontal effects of RME performed in the early phases of mixed dentition. During deciduous and early mixed dentitions, RME produces greater

orthopedic effects14,23 and transfers anchorage to deciduous molars and canines. A classic implant study showed that, in adolescents, skeletal effects corresponded to 35% of expansion, whereas dental effects accounted for 65%.23 On the other hand, in young children, the proportion between skeletal and dental effects was 1:1. Baccetti et al<sup>5</sup> also observed that RME performed before the peak of skeletal maturation produced more skeletal effects than RME performed after the peak. Thus, the periodontal changes related to the orthodontic effect of RME in the early phases of mixed dentition deserve to be differentiated from those observed in late mixed dentition or even in permanent dentition. Therefore, the aim of this study was to investigate, by means of spiral CT, the periodontal bone changes of RME in early mixed dentition using deciduous teeth as anchorage.

# MATERIAL AND METHODS

This study was approved by the School of Dentistry — University of São Paulo/Bauru Institutional Review Board. The sample comprised spiral CT exams taken from 22 orthodontic patients (10 males and 12 females) with mean initial age of 8.1 years (ranging from 6 to 9 years). The exams had been taken for a previous study, <sup>13</sup> in 2002, before CBCT was introduced in Brazil. In selecting the sample, the following inclusion criteria were applied: patients in early mixed dentition, and the presence of constricted maxillary arch with or without posterior crossbites. In the examined sample, all subjects were in the early transitional phase, as described by Van der Linden, <sup>30</sup> and either at stage CS1 or CS2 at the time of treatment. <sup>6</sup> In other words, patients were treated before or at the beginning of the pubertal growth spurt.

Maxillary expansion was performed with Haas-type expanders anchored exclusively on deciduous teeth (Fig 1). For all patients, maxillary deciduous second molars functioned as supporting teeth and received bands, whereas maxillary deciduous canines were bonded to a "C" shape anterior extension wire (Fig 1). The expansion screw was activated at two-quarter turns in the morning and two-quarter turns in the evening for approximately 8 days, reaching a mean opening of 7 mm.

All patients were submitted to computed tomography imaging before expansion and after the active expansion phase, with a mean interval of 30 days in between. A spiral computed tomography machine model Xvision EX (Toshiba Corporation Medical Systems Company,

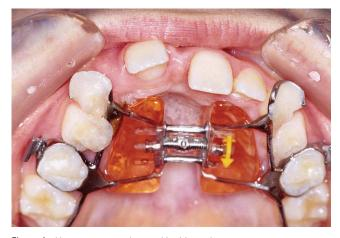

Figure 1 - Haas-type expander used in this study

Otawara-Shi, Japan) was used at 120 kV and 100 mA, with a scanning time of one second per section. A FC 30 scanning filter, field of view (FOV) of 12.6 x 12.6 cm and matrix of 512 x 512 pixels was used. Window width was 2400 HU with a center of 1300 HU.

For standardization of head positioning in all three planes, the perpendicular light beam resource provided by the machine was used; thereby, allowing comparison of images obtained before and after expansion. <sup>18, 19</sup> For that purpose, patients were positioned with Camper's plane perpendicular to the ground, while the longitudinal light beam passed through the center of the glabella and the filtrum, and the transverse light beam passed through the lateral eye canthus. Teeth were kept apart in order

to avoid imaging the mandibular dental arch. One-millimeter thick axial sections were performed parallel to the palatal plane, including the dentoalveolar and basal areas of the maxilla, up to the lower third of the nasal cavity. The imaged area encompassed 36 to 40 mm, totalizing 36 to 40 sections. This protocol results in images with a spacial resolution that ranges from 0.2 to 0.5 mm.<sup>17</sup>

Data were transferred to a network computer work-station (Silicon Graphics, Toshiba Corporation Medical Systems Company, Otawara-Shi, Japan), using Alatoview software (Toshiba Corporation Medical Systems Company, Otawara-Shi, Japan) on which 2D reformatted images were generated and measured by the computerized method. The Allatoview software generates a very small ball size pointer for linear measurements.

Measurement of alveolar bone plate thickness of maxillary posterior teeth at the buccal and lingual aspects was conducted on two axial sections parallel to the palatal plane, one at the level of right maxillary permanent first molar furcation and another at the level of right maxillary deciduous second molar furcation (Figs 2 and 3). Measurements of alveolar bone thickness were performed on magnified images (4x), before and after expansion. Whenever tooth rotations were present, bone plate thickness was measured at the area where the root was closer to the external contour of the alveolar ridge.

Evaluation of the buccal alveolar bone crest level of maxillary posterior teeth was conducted by means

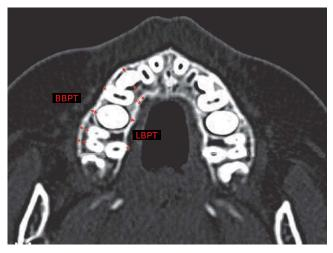

**Figure 2** - Measurements of buccal and lingual bone plate thickness (BBPT and LBPT) of permanent erupted and non-erupted posterior teeth were performed in the axial section, parallel to the palatal plane, passing at the level of right maxillary permanent first molar furcation.

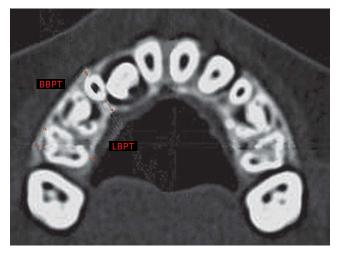

**Figure 3** - Measurements of buccal and lingual bone plate thickness (BBPT and LBPT) of deciduous posterior teeth were performed in the axial section, parallel to the palatal plane, passing at the level of right maxillary deciduous second molar furcation.

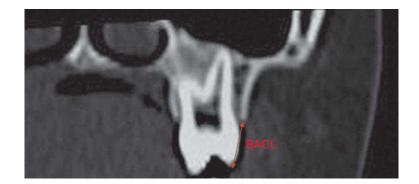

**Figura 4** - Measurement of maxillary posterior teeth buccal alveolar crest level. BACL: buccal alveolar crest level measured from the buccal cusp tip to the buccal alveolar crest.

of orthoradially reformatted images perpendicular to the contour of the dental arch (cross sections), passing through the center of the buccal aspect of the deciduous canines, deciduous first molar and through the center, mesial and distal areas of the buccal aspect of deciduous second molars and permanent first molars. Figure 4 illustrates the linear variable obtained on each of these eight images both before and after expansion.

# Statistical analyses

All measurements were performed twice within a monthly interval by the same calibrated examiner. Statistical analysis was performed taking into account the mean of these two measurements. Each tooth category corresponded to the mean of right and left side teeth. Mean and standard deviation of each variable were calculated before and after expansion, and so were the changes between these stages. An exploratory test revealed normal distribution of data. Therefore, dependent t-tests were used to compare inter-phase changes. Sample size calculation (with an alfa value of 0.05 and statistical power of 90%) revealed that a sample size of 23 was more than enough. Results were regarded as significant for p < 0.05.

# Systemic and casual errors

Casual and systematic errors were calculated by comparing the first and second measurements with Dahlberg's formula and dependent t-test respectively, at a significance level of 5%.

# **RESULTS**

The results of the error of the method are shown in Table 1. Two out of 22 variables had a statistically significant systematic error (LBPT of the permanent first molars and BABCL at the center of deciduous second molars — as shown in Figures 2 and 4). Casual errors ranged from 0.11 (BBPT at the distal region of permanent first molars) to 0.52 (BBPT at the mesial region of permanent first molars).

# Buccal and lingual bone plate thickness (BBPT and LBPT)

Table 2 shows that buccal bone plate thickness of supporting teeth was not significantly changed by RME. Additionally, no changes were observed in the buccal bone plate thickness of tooth germs and permanent first molars (Table 2). The only exceptions were the buccal bone plate of first premolar germ which showed a statistically significant decrease (mean of 0.18 mm), and the buccal bone plate of deciduous second molar which showed a statistically significant decrease at the distal region (mean of 0.3 mm).

No changes were observed for the lingual bone plate thickness of deciduous and permanent teeth (Table 2).

# Buccal alveolar bone crest level (BABCL)

No statistically significant changes were observed in the level of buccal alveolar bone crest of supporting teeth (deciduous canines and deciduous second molars) and permanent first molars (Table 3).

 Table 1 - Systematic and casual errors (dependent t-tests and Dalhberg's formula).

Variables	First	Second		P	Dalhberg				
	Mean <u>+</u> SD	Mean ± SD Mean ± SD							
Buccal bone plate thickness (BBPT)									
Permanent canine germ	1.54 ± 0.60	1.52 <u>+</u> 0.59	0.260	0.798	0.21				
1st premolar germ	0.97 ± 0.46	0.95 ± 0.42	0.356	0.727	0.12				
2 <sup>nd</sup> premolar germ	2.10 ± 1.01	2.15 ± 1.17	-0.612	0.549	0.25				
Deciduous canine	1.13 ± 0.64	1.15 ± 0.68	0.74	0.463	0.12				
Deciduous 2 <sup>nd</sup> molar/mesial	1.11 ± 0.58	1.14 ± 0.59	0.91	0.367	0.12				
Deciduous 2 <sup>nd</sup> molar/distal	1.72 ± 0.70	1.75 ± 0.67	0.95	0.349	0.15				
Permanent 1st molar/mesial	2.96 <u>+</u> 1.21	2.77 <u>+</u> 1.21	1.121	0.277	0.52				
Permanent 1st molar/distal	2.92 ± 0.88	2.87 ± 0.90	1.334	0.200	0.11				
	Lingual bone plate	thickness (LBPT)							
Permanent canine germ	5.60 ± 2.03	5.72 ± 2.07	-1.170	0.259	0.30				
1 <sup>st</sup> premolar germ	3.09 ± 0.97	3.03 ± 1.05	0.637	0.534	0.29				
2 <sup>nd</sup> premolar germ	2.71 ± 1.05	2.74 ± 1.02	-0.421	0.680	0.16				
Deciduous canine	4.73 ± 1.58	4.79 ± 1.61	1.955	0.057	0.16				
Deciduous 2 <sup>nd</sup> molar	1.16 ± 0.55	1.18 ± 0.55	0.64	0.527	0.11				
Permanent 1st molar	1.41 ± 0.57	1.30 ± 0.61	3.082	0.007*	0.13				
	Buccal alveolar crest level (BACL)								
Deciduous canine	9.14 ± 2.02	9.28 <u>+</u> 2.12	-0.690	0.512	0.39				
Deciduous 1st molar	7.66 ± 1.16	7.67 ± 1.18	-0.031	0.976	0.27				
Deciduous 2 <sup>nd</sup> molar/mesial	7.72 <u>+</u> 1.40	7.72 <u>+</u> 1.44	-0.026	0.980	0.35				
Deciduous 2 <sup>nd</sup> molar/center	7.80 ± 0.45	7.98 ± 0.40	-2.545	0.020 *	0.24				
Deciduous 2 <sup>nd</sup> molar/distal	8.10 ± 0.58	8.03 ± 0.62	1.108	0.284	0.18				
Permanent 1st molar/mesial	8.39 ± 1.24	8.50 ± 1.08	-1.130	0.275	0.29				
Permanent 1st molar/center	7.64 <u>+</u> 1.02	7.71 <u>+</u> 1.21	-0.725	0.479	0.27				
Permanent 1st molar/distal	7.79 ± 0.88	7.79 ± 0.90	0.000	1.000	0.22				

<sup>\*</sup>Statistically significant at P < 0.05

 Table 2 - Buccal and lingual bone plate thickness expansion changes (Paired t test).

Variables	n	Pre-	expansion		Postexpansion	Chamman				
		Me	ean <u>+</u> SD		Mean <u>+</u> SD	Changes	· ·	р		
Buccal bone plate thickness (BBPT)										
Permanent canine germ	23	1.32	0.55	1.31	0.71	-0.01	0.109	0.914		
1 <sup>st</sup> Premolar germ	17	0.92	0.41	1.10	0.37	-0.18	-3.318	0.004*		
2nd Premolar Germ										
Canine	20	2.33	1.08	2.28	1.14	-0.05	0.572	0.574		
Deciduous canine	20	1.20	0.82	1.03	0.38	-0.17	0.913	0.373		
Deciduous 2 <sup>nd</sup> molar/mesial	19	1.14	0.50	1.06	0.63	-0.09	0.785	0.443		
Deciduous 2 <sup>nd</sup> molar/distal	19	1.89	0.69	1.59	0.68	-0.30	2.494	0.023 *		
Permanent 1st molar/mesial	22	3.21	1.20	2.90	1.32	-0.31	1.478	0.154		
Permanent 1st molar/distal	22	3.01	0.75	2.95	0.81	-0.05	0.823	0.420		
Lingual bone plate thickness (LBPT)										
Permanent canine germ	19	5.81	2.07	5.47	1.98	-0.34	1.627	0.121		
1 <sup>st</sup> premolar germ	17	3.46	1.30	3.36	1.15	-0.10	0.580	0.570		
2 <sup>nd</sup> premolar germ	18	2.81	1.14	2.85	1.02	0.04	-0.331	0.744		
Deciduous canine	21	4.77	1.72	4.81	1.54	0.04	-0.200	0.844		
Deciduous 2 <sup>nd</sup> molar	17	1.26	0.53	1.19	0.55	-0.07	0.714	0.486		
Permanent 1st molar	20	1.34	0.59	1.42	0.66	0.08	-1.128	0.273		

<sup>\*</sup>Statistically significant at P < 0.05

Table 3 - Buccal alveolar crest level (BACL) expansion changes (Paired t test).

Variables		Pre-expansion	Postexpansion	Chause	ŧ	р
		Mean <u>+</u> SD	Mean <u>+</u> SD	Change		
Deciduous canine	17	9.02 <u>+</u> 2.67	8.01 ± 3.55	-1.01	0.934	0.364
Deciduous 1st molar	20	7.32 <u>+</u> 2.06	7.31 <u>+</u> 2.07	-0.01	0.088	0.931
Deciduous 2 <sup>nd</sup> molar/mesial	18	7.82 ± 0.67	7.60 ± 1.19	-0.22	0.863	0.400
Deciduous 2 <sup>nd</sup> molar/center	22	7.73 ± 0.57	8.03 ± 0.77	0.30	-1.810	0.085
Deciduous 2 <sup>nd</sup> molar/distal	20	7.82 <u>+</u> 1.25	8.30 ± 0.93	0.48	-1.714	0.103
Permanent 1st molar/mesial	20	8.31 <u>+</u> 1.19	8.27 <u>+</u> 0.80	-0.04	0.190	0.851
Permanent 1st molar/center	21	7.68 ± 0.96	7.59 ± 1.10	-0.09	0.474	0.640
Permanent 1st molar/distal	19	7.91 <u>+</u> 0.92	7.81 ± 0.84	-0.10	0.495	0.627

<sup>\*</sup>Statistically significant at P < 0.05

# **DISCUSSION**

Spiral CT proves valuable in assessing alveolar bone thickness and level . Fuhrmann et al<sup>16</sup> demonstrated that buccal and lingual bone plates can be identified in spiral CT images provided that they are at least 0.5 mm thick. On the other hand, when the periodontal ligament space is apparent, CT identifies even thinner buccal and lingual bone plates (0.2 mm). Measurements taken with spiral CT showed high accuracy and precision. While periapical radiographs underestimate horizontal alveolar bone defects in 0.6 to 2.2 mm, spiral CT overestimate them in 0.2 mm. Moreover, previous studies measuring alveolar bone plate thickness and level in spiral CT showed high reproducibility and no-significant errors. <sup>8,18,24</sup>

This study assessed the changes in alveolar bone thickness and level at the region of maxillary posterior teeth after RME was performed during early mixed dentition. The comparison between initial and post expansion CT images was possible due to standardization of head positioning during the exam associated with selection of standardized image sections for measurements. Molar furcation was used as reference to obtain standardized axial sections before and after expansion. This region is relatively stable, since — in reference to the palatal plane — posterior tooth extrusion is very small during RME and may be compensated by tooth buccal tipping.<sup>9</sup>

With regard to changes in buccal bone plate thickness of supporting teeth, deciduous canines, which received a bonded C wire extension, did not reveal reduction in BBPT after expansion (Table 2). Conversely, deciduous second molars, which received bands, showed statistically significant reduction in buccal bone plate thickness at the distal region after expansion, while the mesial aspect of buccal bone plate remained stable (Table 2). The

mean decrease in thickness of the distal aspect of buccal bone plate of deciduous second molars was 0.3 mm. Although statistically significant, this reduction was of lesser magnitude than the reduction in BBPT observed for permanent first molars when RME is performed in permanent dentition. 18,25

RME performed in mixed dentition and anchored exclusively in deciduous teeth produces permanent first molar expansion of one-half the amount of screw expansion, following the orthopedic effect of basal bones. 12 In this study, palatal wire extension was used at permanent first molars and probably produced further orthodontic effect in this region. However, results revealed that buccal bone plate of permanent first molars did not undergo any changes (Table 2). Previous studies assessing changes in buccal bone plate thicknes of posterior teeth after rapid maxillary expansion were performed in permanent dentition 18,25 or in late mixed and permanent dentitions.8 In these previous studies, only permanent teeth were analyzed.8 Garib et al18 reported a significant decrease in buccal bone plate thickness of banded supporting teeth (first premolars and permanent first molars) that ranged from 0.6 to 0.9 mm, three months after expansion. Rungcharassaeng et al<sup>25</sup> corroborated the findings by Garib et al<sup>18</sup> and showed a significant decrease in buccal bone plate thickness of first premolars, second premolars and permanent first molars, with an average of 1.1 mm, 0.8 mm and 1.2 mm, respectively, three months after expansion. Ballanti et al<sup>8</sup> assessed a sample of young patients aged between 8 to 14 years old, and reported a significant decrease in buccal bone plate thickness of supporting maxillary permanent first molars immediately after the active phase of RME. The mean decrease was less than 0.5 mm and tended to recover six months after expansion.

The effects of RME on mixed dentition are similar to the effects observed in permanent dentition, including an orthopedic effect represented by midpalatal suture split and an orthodontic effect represented by buccal movement of posterior teeth. 13,14 The V shaped maxillary split observed after RME, in both occlusal and frontal planes during permanent dentition, is also observed during mixed dentition. 13,14 However, maxillary halves separation is greater in mixed dentition and corresponds to 50% of screw activation, while in permanent dentition it corresponds to approximately 30% of screw activation.<sup>23</sup> Consequently, the amount of orthodontic effect decreases in mixed dentition in comparison to permanent dentition. Considering that periodontal bone changes are related to tooth movement in the alveolar ridge, it would be expected that RME during the mixed dentition causes less changes in buccal bone plate thickness, as confirmed in this study.

Lingual bone plate thickness (LBPT) of supporting teeth and permanent first molars did not change after RME (Table 2). A previous study performed in permanent dentition reported an increase in lingual bone thickness of posterior teeth after RME, thereby reflecting the buccal movement of these teeth.<sup>18</sup> This increase had a mean value of 0.7 to 1.4 mm, three months after expansion.<sup>18</sup> The absence of changes in lingual bone plate thickness in mixed dentition observed in this study can be explained by the smaller amount of orthodontic effects caused by RME during childhood.<sup>5,23</sup> Furtheremore, the relatively short interval between the first and second CT exam might have influenced the results. A previous study assessing patients in permanent and late mixed dentitions reported that lingual bone plate thickness of permanent first molars did not immediately change after the active phase of expansion; however, an increase was observed 6 months after RME.8

All patients comprising the sample had maxillary permanent canines and premolars unerupted when RME was performed. Thus, one of the goals of the present study was to observe the behavior of posterior tooth germs during expansion. Results showed that buccolingual position of posterior tooth germs is not affected by RME. Thickness of buccal and lingual bone plates of posterior tooth germs remained unchanged from T1 to

T2 (Table 2). Only the buccal bone plate of first premolars germs demonstrated a small decrease. Such decrease might be related to tooth eruption, although the mean decrease of 0.18 mm is not clinically relevant. It is interesting to note that a favorable side effect of RME in early mixed dentition consists in facilitating eruption of palatally displaced maxillary permanent canines.<sup>7</sup> This aspect can be regarded as a "bonus" of early expansion therapy at the maxillary arch.

The level of buccal alveolar crest of posterior teeth showed a slight reduction in the distal region of deciduous second molars, only; although changes were not statistically significant (Table 3). Results indicated that bone dehiscences did not occurr immediately after RME in the early mixed dentition. In permanent dentition, Garib et al<sup>18</sup> found that banded teeth showed a significant reduction in buccal alveolar crest level, with a mean loss of 7 mm in the first premolar and 3.5 mm at the mesial aspect of first molars. Rungcharassaeng et al<sup>25</sup> observed significant vertical bone losses at the buccal aspect of all supporting teeth after RME in permanent dentition. The mean change in buccal crest level of first premolars, second premolars and first molars was 4.4, 1.3 and 2.9 mm, respectively.<sup>25</sup> Therefore, RME performed in early mixed dentition seems to preserve the integrity of buccal bone plate more than RME performed in permanent dentition. The possible explanation is that the reduced orthodontic effect of RME on mixed dentition in comparison to permanent dentition<sup>5,23</sup> is not enough for moving posterior teeth throughout the alveolar bone.

Evidence provided by current investigation suggests that early mixed dentition proves adequate to accomplish orthopedic expansion. In addition to good stability<sup>26</sup> and greater orthopedic effect,<sup>5,23</sup> RME performed in early mixed dentition may avoid collateral buccal bone changes that predispose gingival recession in the long-term.

# **CONCLUSION**

RME performed in early mixed dentition did not produce immediate undesirable effects on alveolar bone morphology of maxillary posterior teeth, mainly in terms of bone dehiscences and decrease in buccal bone plate thickness.

### REFERENCES

- Andlin-Sobocki A, Bodin L. Dimensional alterations of the gingiva related to changes of facial/lingual tooth position in permanent anterior teeth of children. A 2-year longitudinal study. J Clin Periodontol. 1993;20(3):219-24.
- Andlin-Sobocki A, Persson M. The association between spontaneous reversal of gingival recession in mandibular incisors and dentofacial changes in children. A 3-year longitudinal study. Eur J Orthod. 1994;16(3):229-39.
- Artun J, Grobety D. Periodontal status of mandibular incisors after pronounced orthodontic advancement during adolescence: a follow-up evaluation. Am J Orthod Dentofacial Orthop. 2001;119(1):2-10.
- Artun J, Krogstad O. Periodontal status of mandibular incisors following excessive proclination. A study in adults with surgically treated mandibular prognathism. Am J Orthod Dentofacial Orthop. 1987;91(3):225-32.
- Baccetti T, Franchi L, Cameron CG, McNamara JA Jr. Treatment timing for rapid maxillary expansion. Angle Orthod. 2001;71(5):343-50.
- Baccetti T, Franchi L, McNamara JA Jr. An improved version of the cervical vertebral maturation (CVM) method for the assessment of mandibular growth. Angle Orthod. 2002;72(4):316-23.
- Baccetti T, Mucedero M, Leonardi M, Cozza P. Interceptive treatment of palatal impaction of maxillary canines with rapid maxillary expansion: a randomized clinical trial. Am J Orthod Dentofacial Orthop. 2009:136(5):657-61.
- Ballanti F, Lione R, Fanucci E, Franchi L, Baccetti T, Cozza P. Immediate and post-retention effects of rapid maxillary expansion investigated by computed tomography in growing patients. Angle Orthod. 2009;79(1):24-9.
- Byrum AG Jr. Evaluation of anterior-posterior and vertical skeletal change vs. dental change in rapid palatal expansion cases as studied by lateral cephalograms. Am J Orthod. 1971;60(4):419.
- Cavalcanti MG, Yang J, Ruprecht A, Vannier MW. Accurate linear measurements in the anterior maxilla using orthoradially reformatted spiral computed tomography. Dentomaxillofac Radiol. 1999;28(3):137-40.
- Cavalcanti MG, Yang J, Ruprecht A, Vannier MW. Validation of spiral computed tomography for dental implants. Dentomaxillofac Radiol. 1998:27(6):329-33
- Cozzani M, Rosa M, Cozzani P, Siciliani G. Deciduous dentition-anchored rapid maxillary expansion in crossbite and non-crossbite mixed dentition patients: reaction of the permanent first molar. Prog Orthod. 2003;4:15-22.
- Silva Filho OG, Lara TS, Almeida AM, Silva HC. Evaluation of the midpalatal suture during rapid palatal expansion in children: a CT study. J Clin Pediatr Dent. 2005;29(3):231-8.
- Silva Filho OG, Montes LA, Torelly LF. Rapid maxillary expansion in the deciduous and mixed dentition evaluated through posteroanterior cephalometric analysis. Am J Orthod Dentofacial Orthop. 1995;107(3):268-75.
- Engelking G, Zachrisson BU. Effects of incisor repositioning on monkey periodontium after expansion through the cortical plate. Am J Orthod. 1982;82(1):23-32.

- Fuhrmann RA, Bucker A, Diedrich PR. Assessment of alveolar bone loss with high resolution computed tomography. J Periodontal Res. 1995;30(4):258-63.
- Fuhrmann RA, Wehrbein H, Langen HJ, Diedrich PR. Assessment of the dentate alveolar process with high resolution computed tomography. Dentomaxillofac Radiol. 1995;24(1):50-4.
- Garib DG, Henriques JF, Janson G, Freitas MR, Fernandes AY. Periodontal effects of rapid maxillary expansion with tooth-tissue-borne and toothborne expanders: a computed tomography evaluation. Am J Orthod Dentofacial Orthop. 2006;129(6):749-58.
- Garib DG, Henriques JF, Janson G, Freitas MR, Coelho RA. Rapid maxillary expansion--tooth tissue-borne versus tooth-borne expanders: a computed tomography evaluation of dentoskeletal effects. Angle Orthod. 2005;75(4):548-57.
- Haas AJ. Palatal expansion: just the beginning of dentofacial orthopedics.
   Am J Orthod. 1970;57(3):219-55.
- Haas AJ. Rapid expansion of the maxillary dental arch and nasal cavity by opening the midpalatal suture. Angle Orthod. 1963;31(2):73-90.
- 22. Haas AJ. The treatment of maxillary deficiency by opening the midpalatal suture. Angle Orthod. 1965;35(3):200-17.
- 23. Krebs A. Midpalatal suture expansion studies by the implant method over a seven-year period. Rep Congr Eur Orthod Soc. 1964;40:131-42.
- Loubele M, Van Assche N, Carpentier K, Maes F, Jacobs R, van Steenberghe D, et al. Comparative localized linear accuracy of small-field cone-beam CT and multislice CT for alveolar bone measurements. Oral Surg Oral Med Oral Pathol Oral Radiol Endod. 2008;105(4):512-8.
- Rungcharassaeng K, Caruso JM, Kan JY, Kim J, Taylor G. Factors affecting buccal bone changes of maxillary posterior teeth after rapid maxillary expansion. Am J Orthod Dentofacial Orthop. 2007;132(4):428.e1-8.
- Spillane LM, McNamara JA Jr. Maxillary adaptation to expansion in the mixed dentition. Semin Orthod. 1995;1(3):176-87.
- Starnbach H, Bayne D, Cleall J, Subtelny JD. Facioskeletal and dental changes resulting from rapid maxillary expansion. Angle Orthod. 1966;36(2):152-64.
- 28. Steiner GG, Pearson JK, Ainamo J. Changes of the marginal periodontium as a result of labial tooth movement in monkeys. J Periodontol. 1981;52(6):314-20.
- Thilander B, Nyman S, Karring T, Magnusson I. Bone regeneration in alveolar bone dehiscences related to orthodontic tooth movements. Eur J Orthod. 1983;5(2):105-14.
- Van der Linden FPGM. Development of the dentition. Chicago: Quintessence: 1983
- Wehrbein H, Fuhrmann RA, Diedrich PR. Periodontal conditions after facial root tipping and palatal root torque of incisors. Am J Orthod Dentofacial Orthop. 1994;106(5):455-62.
- Wennstrom JL, Lindhe J, Sinclair F, Thilander B. Some periodontal tissue reactions to orthodontic tooth movement in monkeys. J Clin Periodontol. 1987;14(3):121-9.
- 33. Wertz RA. Skeletal and dental changes accompanying rapid midpalatal suture opening. Am J Orthod. 1970;58(1):41-66.