Lateral cephalometric radiograph *versus* lateral nasopharyngeal radiograph for quantitative evaluation of nasopharyngeal airway space

Suelen Cristina da Costa Pereira¹, Rejane Targino Soares Beltrão², Guilherme Janson³, Daniela Gamba Garib³

DOI: http://dx.doi.org/10.1590/2176-9451.19.4.089-093.oar

Objective: This study compared lateral radiographs of the nasopharynx (LN) and lateral cephalometric radiographs (LC) used to assess nasopharyngeal airway space in children.

Material and Methods: One examiner measured the nasopharyngeal space of 15 oral breathing patients aged between 5 and 11 years old by using LN and LC. Both assessments were made twice with a 15-day interval in between. Intergroup comparison was performed with t-tests ($P \le 0.05$).

Results: Comparison between LN and LC measurements showed no significant differences.

Conclusion: Lateral cephalometric radiograph is an acceptable method used to assess nasopharyngeal airway space.

Keywords: Radiology. Nasopharynx. Orthodontics.

How to cite this article: Pereira SCC, Beltrão RTS, Janson G, Garib DG. Lateral cephalometric radiograph *versus* lateral nasopharyngeal radiograph for quantitative evaluation of nasopharyngeal airway space. Dental Press J Orthod. 2014 July-Aug;19(4):89-93. DOI: http://dx.doi.org/10.1590/2176-9451.19.4.089-093.oar

 $\textbf{Submitted:}\ June\ 09,\ 2012\ \textbf{-}\ \textbf{Revised}\ \textbf{and}\ \textbf{accepted:}\ January\ 09,\ 2013$

» Patients displayed in this article previously approved the use of their facial and intraoral photographs.

Contact address: Suelen Cristina da Costa Pereira E-mail: sucristina@hotmail.com

[»] The authors report no commercial, proprietary or financial interest in the products or companies described in this article.

¹PhD Orthodontic Resident, School of Dentistry — University of São Paulo/

²PhD in Orthodontics, School of Dentistry — University of São Paulo/Bauru.

³Full professor, Department of Orthodontics, School of Dentistry — University of São Paulo/Bauru.

INTRODUCTION

Two modalities of conventional and extraoral radiographs are used to assess nasopharyngeal airway space: lateral nasopharyngeal radiograph (LN), also known as cavum radiography, and lateral cephalometric radiograph (LC). The former is requested most frequently by physicians to assess the nasopharynx of patients with nasal obstruction, whereas the latter has been used for several years in Orthodontics to assess the morphology and development of dental occlusion, including soft and skeletal tissues of the face. Moreover, several authors show that lateral cephalometric radiograph allows one to assess adenoid and dimension of nasopharynx. 1-11

With the aim of establishing a baseline for measuring nasopharyngeal space on lateral radiographs, Mc-Namara Jr⁷ defined it as the shortest distance between the convex surface of the adenoid (or posterior wall of nasopharynx) and the dorsal surface of the soft palate. Patients with nasopharynx width less or equal to 5 mm reveal apparent airway obstruction. It is used only as an indicator of possible airway impairment. A more accurate diagnosis can be made only by an otorhinolaryngologist during clinical examination.

According to Kohler¹² and Almeida et al,³ lateral cephalometric radiograph and lateral nasopharyngeal radiograph can be used by orthodontists and otorhinolaryngologists as integrated medical-dental examinations. Moreover, they can be obtained during the same procedure, which eliminates the need for additional radiographic exposure.

Ikino et al² assessed the degree of nasopharynx obstruction by means of applying Cohen and Konak²¹ score to both lateral cephalometric radiograph and lateral nasopharyngeal radiograph. His results revealed that similar outcomes were produced by both radiographs in 73.1% of children. The author stated that lateral cephalometric radiograph yields better results in comparison to lateral nasopharyngeal radiograph, since patient's head positioning is standardized in the former. Head position is fixed in LC, which avoids variation in the sagittal and transverse planes and allows a more secure airway analysis without the artifacts produced by head rotation. This information is important since children hardly remain in the desired position. Based on these findings, the authors concluded that LC is the radiograph of choice for assessing nasal obstruction due to equally showing nasopharynx airway and minimizing changes in head positioning.

According to Almeida et al,³ computed tomography (CT) is also used in diagnosis of nasopharyngeal obstruction; however, despite being more accurate, it is also more expensive. Montgomery et al¹³ evaluated the results obtained by tomography and concluded that radiographic examination is poor in information. The authors suggest that CT should be used as the gold standard. Conversely, cephalometric radiography should be used to determine whether a more detailed tracking is necessary or not, bearing in mind that this is a two-dimensional and, therefore, limited examination.

No previous study compared lateral nasopharyngeal radiograph with lateral cephalometric radiograph used for quantitative evaluation of nasopharynx. For this reason, the objective of this study was to compare lateral cephalometric radiograph and lateral nasopharyngeal radiograph for a quantitative evaluation of nasopharyngeal airway space.

MATERIAL AND METHODS

This research was approved by the Federal University of Paraîba (UFPB) Institutional Review Board under protocol 574/06. All research subjects signed an informed consent form. This study assessed the orthodontic records of patients from the School of Dentistry of the University of São Paulo. In selecting the sample, the following inclusion criteria were applied: patients aged between 5 and 11 years old; recent lateral cephalometric radiograph of good quality (Fig 1A); signs of mouth breathing including open mouth posture, short upper lip and everted lower lip; large, varying degrees of narrow face; small nostrils, and poorly developed, deep, narrow palate which demonstrated the need for otorhinolaryngologist analysis.

The final sample comprised 15 patients who were referred to an otorhinolaryngologist for examination of the nasopharynx. A lateral nasopharyngeal radiograph (Fig 1B) was requested for all patients as a supplementary diagnostic tool. The interval between LC and LN was less than three months. Seven patients (46.7%) were males, whereas 8 (53.3%) were females. Patients had a mean age of 8.07 ± 1.58 years (varying from 5 to 11 years) as shown in Table.

Radiographs were manually traced by the same operator using Ultraphan sheets and a 0.35 mm mechanical pencil. Nasopharyngeal space was measured in millimeters with a ruler, from the point of the anterior half

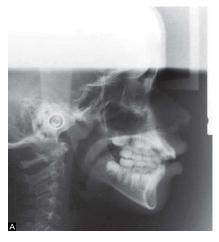

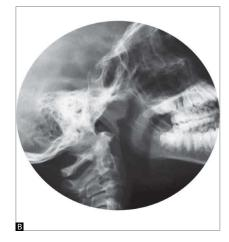

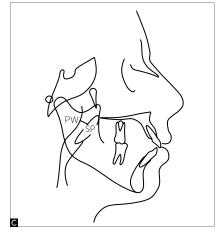

Figure 1 - A) Nasopharyngeal space measurement expressed in millimeters from the point of the anterior half of the contour of the soft palate (SP) to the nearest point of the pharyngeal wall (PW). B) Lateral nasopharyngeal radiograph (LN). C) Lateral cephalometric radiograph (LC).

of the contour of the soft palate to the nearest point of the nasopharyngeal posterior wall (Fig 1C).

Rotograph Plus (Villa Sistemi Medicali, Buccinasco, Italy) was used for lateral cephalometric radiograph, while Siemens (AG, Munich, Germany) was used for lateral nasopharyngeal radiograph under 10% and 20% image magnification, respectively. Magnification factors were corrected before comparison.

LC was obtained with the patient positioned in a cephalostat with the Frankfurt Horizontal Plane (FHP) parallel to the ground, lips at rest and in centric occlusion. Focus-sagittal midplane distance was 1.52 m and the exposure parameters were 85 KVp, 10 mA and 0.5 to 1 second of exposure time, depending on patient's age.

LN was performed with the child standing in profile with the head horizontally oriented and the mouth closed during inspiration. Focus-sagittal midplane distance was 1.42 m and the exposure parameters were 64 kV and 3.5 mA.

Data were processed in a statistical program (SPSS 11.0) for descriptive and inferential analyses. To calculate error of the method, all radiographs were remeasured after a 15-day interval. The formula proposed by Dahlberg¹⁴ (Se² = Σ d²/2n) was used to estimate the order of magnitude of casual errors, while systematic errors were analyzed by paired t-tests, as advocated by Houston.¹⁵ Independent t-tests were used for intergroup comparison of nasopharynx width in LC and LN (significance level was set at 5%).

RESULTS

Casual errors were 0.56 and 0.07 for LN and LC, respectively. No statistically significant systematic errors were observed (Table 1).

There were no significant differences between nasopharynx measurements in LN and LC (Table 1).

DISCUSSION

Intragroup analyses showed no significant errors when the first and second measurements for lateral nasopharyngeal radiograph and lateral cephalometric radiograph were compared, thus demonstrating good precision and reproducibility of measurements.

Previous studies reported that nasopharynx evaluation is important to diagnose adenoid size and permeability of airway space. 16,17,18 This study aimed at comparing nasopharynx width in LC and LN. Correction of image magnification of both types of radiograph allowed comparison of nasopharynx measurements. No significant differences were observed between LC and LN (Table 1), corroborating the study by Ikino et al.² These authors conducted a qualitative analysis of nasopharynx and found an agreement in the degree of airway space obstruction for both types of radiographs, an important factor to consider when dealing with patients who will undergo orthodontic treatment and are likely to have lateral cephalometric radiograph requested for diagnosis, regardless of their respiratory condition. For these patients, evaluation of nasopharynx by means of LC can avoid unnecessary financial and biological costs of taking an extra radiographic exam. 1,19,20

Table 1 - Patients' age, analysis of systemic and random errors and comparison between nasopharynx width in LC and LN.

	Patien	ts' age (years)				
Mean	Standard deviation		Minimum		Maximum	
8.07	1.58		5		11	
Analysis of systemic and random errors						
	First analysis	First analysis		Second analysis		
	Mean	SD*	Mean	SD*	P**	Dahlberg
Lateral cephalometric radiograph	11.92	5.41	11.66	5.03	0.212	0.56
Lateral nasopharyngeal radiograph	11.47	3.16	11.49	3.17	0.427	0.07
Comparison between nasopharynx width in LC and LN						
Lateral cephalometric radiograph		Lateral nasopharyngeal radiograph				T-test
Mean	SD	Mean			SD	
11.82	5.22	11.48		3	3.16	

 $SD^* = Standard deviation P^{**} = 0.05$

The technique used to obtain LC yields better results in comparison to LN, since patient's head positioning is standardized in the former. For this reason, it avoids variations in the sagittal, frontal and transverse planes. Rotation of the head may produce undesired effects, especially in children who do not always remain in a desired position.² In addition, LC has the advantage of having a fixed distance between focal point and film.²¹

Major et al²² assessed the capability of lateral cephalometric radiographs to diagnose hypertrophied adenoids and obstructed nasopharyngeal airway. They conducted a systematic literature review and concluded that LC performed reasonably well in evaluating adenoid size. Quantitative measures of adenoid area and subjective grading of adenoid size on LCs had reasonable correlations with actual adenoid size.

Barbosa et al¹ compared the use of LC and endoscopy of nasopharynx to evaluate nasopharynx obstruction.

They concluded that LC allows visualization of soft and hard tissue structures, in addition to assessing location, configuration and growth of nasopharynx and adenoid tissue. Moreover, it allows structures closely related to oral cavity and nasopharynx to be visualized. Although this type of radiograph has greater limitations in comparison to two-dimensional interpretation of nasopharynx, it has proved to be effective as a diagnostic tool. This fact was evidenced by the strong correlation between LC results and nasal endoscopy.

CONCLUSION

No significant differences were found between measurements obtained with lateral nasopharyngeal radiograph and lateral cephalometric radiograph. Lateral cephalometric radiograph proved an acceptable method to evaluate nasopharyngeal airway space by both the orthodontist and the otorhinolaryngologist.

REFERENCES

- Barbosa MC, Knop LAH, Lessa MM, Araujo TM. Avaliação da radiografia cefalométrica lateral como meio de diagnóstico da hipertrofia da adenoide. Rev Dental Press Ortod Ortop Facial. 2009;14(4):83-91.
- Ikino CMY, D'Antonio WEPA, de la Cortina RAC, Lessa M, Castilho AM, Goto EY, et al. Tele-radiografia lateral de crânio e radiografia de cavum: estudo comparativo em crianças com obstrução nasal. Rev Bras Otorrinolaringol. 2000:66(6):592-6
- Almeida RCC, Artese F, Carvalho FAR, Cunha RD, Almeida MAO. Comparison between cavum and lateral cephalometric radiographs for the evaluation of the nasopharynx and adenoids by otorhinolaryngologists. Dental Press J Orthod. 2011;16(1):32-3
- David AF, Castilho JCM. Estudo comparativo entre os traçados manual e computadorizado da análise do espaço aéreo nasofaríngeo em radiografias cefalométricas laterais. Ortodontia. 1999;32(2):88-93.
- Chami FAI. Avaliação nasofibroscópica e radiológica de pacientes com hiperplasia da amígdala faríngea. Rev Bras Atual Otorrinolaringol. 1998;5(4):118-24.
- Cohen LM, Koltai PJ, Scott JR. Lateral cervical radiographs and adenoid size: do they correlate? Ear Nose Throat J. 1992;71(12):638-42.
- McNamara JA Jr. A method of cephalometric evaluation. Am J Orthod. 1984;86(6):449-69.
- Poole MN, Engel GA, Chaconas SJ. Nasopharyngeal cephalometrics. Oral Surg Oral Med Oral Pathol. 1980;49(3):266-71.
- Holmberg H, Linder-Aronson S. Cephalometric radiographs as a means of evaluating the capacity of the nasal and nasopharyngeal airway. Am J Orthod. 1979;76(5):479-90.
- Fujioka M, Young LW, Girdany BR. Radiographic evaluation of adenoidal size in children: adenoidal-nasopharyngeal ratio. AJR Am J Roentgenol. 1979;133(3):401-4.
- Pruzansky S. Roentgencephalometric studies of tonsils and adenoids in normal and pathologic states. Ann Otol Rhinol Laryngol. 1975;84(2 pt 2 Suppl 19):55-62.

- Köhler GI. Mensuração dosimétrica e otimização imageológica de exames radiológicos na face infantil e adolescente. Departamento de Engenharia Biomédica [dissertação]. Curitiba (PR): Centro Federal de Educação Tecnológica do Paraná; 2005.
- Montgomery WM, Vig PS, Staab EV, Matteson SR. Computed tomography: a three-dimensional study of the nasal air way. Am J Orthod. 1979;76(4):363-75.
- Dahlberg G. Statistical methods for medical and biological students. New York: Interscience; 1940.
- Houston WJB. The analysis of errors in orthodontic measurements. Am J Orthod. 1983;83(5):382-90.
- Paradise JL, Bernard BS, Colborn DK, Janosky JE. Assessment of adenoidal obstruction in children: clinical signs versus roentgenographic findings. Pediatrics 1998;101(6):979-86.
- Weimert TA. Evaluation of the upper airway in children. Ear Nose Throat J. 1987;66:196-200.
- Jeans WD, Fernando DC, Maw AR. How should adenoidal enlargement be measured? A radiological study based on interobserver agreement. Clin Radiol. 1981;32(3):337-40.
- Cassano P, Gelardi M, Cassano M, Fiorella ML, Fiorella R. Adenoid tissue rhinopharyngeal obstruction grading based on fiberendoscopic findings: a novel approach to therapeutic management. Int J Pediatr Otorhinolaryngol. 2003;67(12):1303-9.
- Kubba H, Bingham BJ. Endoscopy in the assessment of children with nasal obstruction. J Laryngol Otol. 2001;115(5):380-4.
- 21. Cohen D, Konak S. The evaluation of radiographs of the nasopharynx. Clin Otolaryngol Allied Sci. 1985;10(2):73-8.
- Major MP, Flores-Mir C, Major PW. Assessment of lateral cephalometric diagnosis of adenoid hypertrophy and posterior upper airway obstruction: a systematic review. Am J Orthod Dentofacial Orthop. 2006;130(6):700-8.