Three-rooted premolar treated with conventional endodontics: 24-month follow-up case report

Maria Tereza Pedrosa **ALBUQUERQUE**¹ Felipe Leon **SANTANA**¹ Juliana Yuri **NAGATA**²

DOI: https://doi.org/10.14436/2358-2545.10.1.068-073.oar

ABSTRACT

Introduction: The thorough knowledge of the internal anatomy of tooth is one of the determining factors for the success of endodontic treatment. Three-rooted second maxillary premolars represent a rare occurrence during endodontic treatment, making its description in the literature an important contribution. This paper describes the endodontic treatment of maxillary second premolar with three separated root canals. **Case report:** The patient exhibited a right maxillary second premolar affected by continuous pain that was exacerbated by cold testing. Periapical radiograph analysis suggested the presence of three separated roots, which was confirmed during the careful access to the pulp chamber. The tooth was treated with manual instrumentation technique and filled through lateral condensation technique. One and two-years follow-up visits revealed absence of clinical and radiographic signals. **Conclusion:** The presence of three root canals in second maxillary premolars may compromise endodontic treatment success. Meanwhile, a conscious knowledge of anatomy and a careful diagnosis do not exclude the treatment of anatomic variations by a general dentist without the use of technological resources.

Keywords: Root canal therapy. anatomy. Anatomic Variation.

How to cite: Albuquerque MTP, Santana FL, Nagata JY. Three-rooted premolar treated with conventional endodontics: 24-month follow-up case report. Dental Press Endod. 2020 Jan-Apr;10(1):68-73. DOI: https://doi.org/10.14436/2358-2545.10.1.068-073.oar

¹ Universidade Federal da Bahia, Departamento de Clínica Odontológica (Salvador/BA, Brazil).
² Universidade Federal de Sergipe, Departamento de Odontologia (Lagarto/SE, Brazil).

» The authors report no commercial, proprietary or financial interest in the products or companies described in this article.

» Patients displayed in this article previously approved the use of their facial and intraoral photographs.

Submitted: May 12, 2018. Revised and accepted: February 11, 2019.

Contact address: Maria Tereza Pedrosa Albuquerque E-mail: terezapedrosa@hotmail.com

Introduction

Optimal prognosis for endodontic treatment requires profuse knowledge of root canal system anatomy, including the awareness of possible morphological variations within each dental group. These anatomic conditions might challenge the endodontic therapy mainly during the root canal system negotiation, since it might require special attention and knowledge from the professionals.^{1,2,3,4} Even with all the cautiousness, 23% of endodontically treated teeth have failed due to missed root canals that were left untreated with remaining infection⁵. Furthermore, these extra root canals were reported to increase in 4.38 times the chance of apical periodontitis development that may be associated to a periapical radiolucency.⁵⁻⁸

Among these variations, maxillary premolars often have presented two roots, each one containing one canal, with their entrances located beneath buccal and palatal cusps during coronary access.^{9,10} This disposure generally respects external coronary anatomic format of the tooth; however, maxillary premolars may also present extra roots and additional canals. The prevalence of three root canals in the first upper premolars has varied from 0.5 to 6%, 11,12,13 and similarly, maxillary premolars with three separated roots have been described with lower incidences varying from 0.3 to 2%.^{11,13-16} Moreover, in vitro investigations was analysed more than 600 teeth and this demonstrated a prevalence of only 1.1% of premolars with three canals.¹² This low prevalence numbers shows a very rare condition in the clinic routine. Its eventual appearance, however, must be detected correctly and the professional must be prepared to perform a precise diagnosis and treatment.

The lack of detection of these extra root canals may cause endodontic treatment failure due to the maintenance of the infection into the untouched canals, therefore the study of these possible anatomic variations represent a relevant aspect to disseminate technical experiences of handling these cases. Occasionally, these conditions, when properly detected, may also be effectively treated through conventional resources and techniques, and despite most of the studies have demonstrated the use of advanced technologies to handle anatomic variations,¹⁷⁻²⁰ no report has shown the use of manual endodontic instruments and traditional filling technique to achieve clinical and radiographic success. Thus, this report aims to describe the presence of three-rooted maxillary second premolar treated through traditional endodontic techniques and followed-up for 24 months.

Case report

A 38-year-old female patient was referred to Endodontic Clinic claiming continuous pain in the posterior right maxillary area, exacerbated by cold drinking and not reacting to analgesics. Though the patient could not identify the tooth that was causing the pain, the clinical exam demonstrated extensive unsatisfactory restoration in the second maxillary right premolar that was over responsive with slow regression to cold test.

Radiographic exam demonstrated the presence of radiolucency below an extensive restoration on the second maxillary right premolar, suggesting the presence of caries with great proximity to pulp chamber (Fig 1A). In addition, a careful analysis of the radiographic image indicated the possible presence of anatomic variation in the root, suggesting a three-rooted conformation (Fig 1B). Both clinical and radiographic data lead to the diagnosis of symptomatic irreversible pulpitis. Endodontic treatment was proposed to the patient to relieve her symptoms.

The treatment was initiated through application of topical anesthesia (Benzotop 200mg/g, Rio de Janeiro, Brazil), followed by local anesthesia with 2% lidocaíne + 1:100.000 epinephrine (ALPHACAINE 100, DFL, Rio de Janeiro, Brazil). Following anesthesia, tooth was isolated with rubber dam and all the unsatisfactory restoration and carious tissue was removed using round carbide bur (KG SorensenT, Barueri, Brazil). Pulp chamber access and cavity shape were established with diamond burs (KG Sorensen T, Barueri, Brazil), and high-speed handpiece (Fig 1C).

Root canals were copiously irrigated with 1% sodium hypochlorite (Milton solution, Asfer, São Caetano do Sul, São Paulo, Brazil) to neutralize all the toxic content. Subsequently, the three root canals were located: mesio-buccal, disto-buccal and palatal canals and were explored with manual endodontic files (Dentsply/Maillefer, Petrópolis, Rio de Janeiro, Brazil). The exploration files were kept in position for radiographic working length determination (Fig. 1D)

that was associated with the use of electronic apex locator (Propex II, Dentsply/Maillefer, Petrópolis, Rio de Janeiro, Brazil), in order to confirm the root canal dimension.

Once working length was established, the three root canals were instrumented through crown-down technique, using manual endodontic files in decreasing order, finalizing with a k-file #30 as the last used endodontic file, in all the root canals. During all the mechanical preparation, root canals were copiously irrigated with 1% sodium hypochlorite (Milton solution, Asfer, São Caetano do Sul, São Paulo, Brazil) to remove all the inflamed pulp tissue and possible infection. After the chemical mechanical preparation , root canals were covered with calcium hydroxide (Biodinâmica, Ibiporã, Paraná, Brazil) intracanal medication and the tooth was restored with temporary endodontic material (Coltosol - Coltene, Rio de Janeiro, Brazil).

After 7 days, the tooth was anesthetized and isolated in order to allow intracanal medication removal, through copious irrigation with 1% sodium hypochlorite and manual k-file. Next, final irrigation with 17% EDTA (Biodinâmica, Ibiporã, Paraná, Brazil) was performed during 3 minutes under agitation, in the meantime of gutta-percha point radiograph proof. Root canal filling was accomplished through lateral condensation technique using zinc oxide cement (EndoFill, Dentsply/Maillefer, Petrópolis, Rio de Janeiro, Brazil) (Fig. 1E). The excess of filling material in the coronary portion was cleaned, the tooth was restored with composite resin (Opallis, FMG, Joinville, Santa Catarina, Brazil), and a final radiograph showed complete filling of the three root canals (Fig 1F and 1G). The patient was followed-up after 24 months and she did not demonstrate signal/symptoms or the presence of periapical radiolucency.

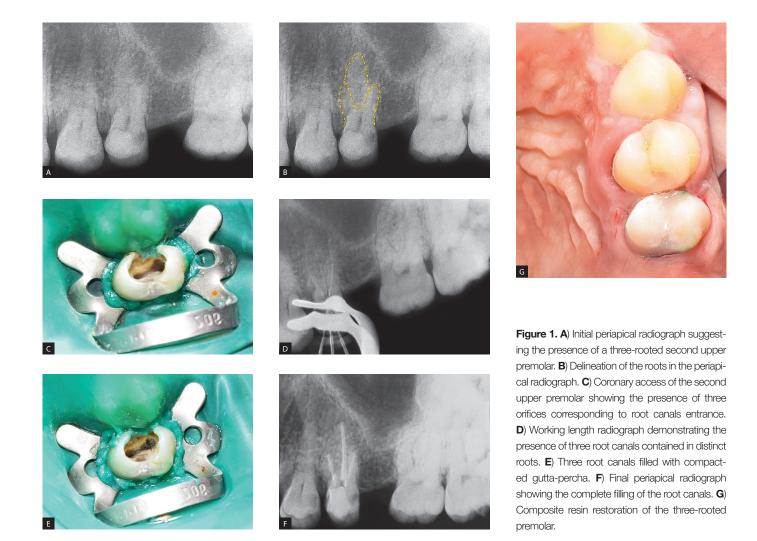

Discussion

Upper premolars genuine anatomy includes the prevalence of one or two root canals. However, they might have three root canals, mostly when it comes to Afro-descendants of male gender (83.3%). This is a likely reality in Salvador, which is considered the city with larger Afro-descendants population in Brazil.²¹⁻²³ Despite the infrequency of this condition, a high incidence of neglected canals into upper premolars group (46.5%) has been demonstrated in endodontically treated teeth analyzed by cone beam tomography.⁵ Taking this into consideration, the meticulous analysis of the tooth anatomy in the initial x-ray and the attention to some tooth external characteristics (e.g. tooth crown) are essential to guarantee the identification of extra canals, therefore ensuring the treatment of all root canal system.²⁴

Considering a 2-dimensional view of a 3-dimensional structure provided by the x-ray, intentional shifts of the x-ray beam from the ortho-radial position may help to identify root anatomy variations.²⁵ Although different x-ray beam angulations may help to identify root anatomy variations, in the current study, an ortho radial x-ray incidence image was sufficient to suggest a different upper premolar root anatomy, pointing to the possibility of extra root canals. Thus, some characteristics were crucial to suspect that a third root in the upper premolar could exist. Some of the characteristics that engendered the suspicion were the wide outline of the root and a sudden variation in radiographic density of the root canal space. This last radiographic observation has been reported as "fast break", which might resemble a root canal bifurcation.⁵ Nevertheless, despite the importance of x-ray for the diagnosis of endodontic cases, when uncertain conclusions concerning anatomic variations persist, cone beam computed tomography (CBCT) is considered a precise instrument to confirm, by a 3-dimensional standpoint, the suspicious of an extra canal, since it points to the root exact location.²⁶⁻²⁹ When compared to conventional periapical images, CBCT has demonstrated more accuracy in early diagnoses of extra canals, root fractures and root resorptions.^{22,27-29} It is well established that the main methods used by endodontists to detect extra root canals are the radiography and the CBCT. The latter was essential to detect a rare condition of C-shaped root configuration and 3 canals within a mandibular second premolar.²⁸ Thus, a study was carried to compare the accuracy of radiography and CBCT in locating extra root canals. It was observed that, among the endodontists, the CBCT presented superior accuracy (40%) when compared to the periapical x-ray.³⁰

Tallying the relevance of image interpretation resources, the advance in illumination and magnification devices also seems to improve the operative field, since it enables the endodontist to see, in better conditions, the root canal entrances and, consequently, reduces the chance of leaving a root canal.³¹ In the present case, the endodontic therapy was performed in a public dentistry school that does not provide any of the above mentioned technological means, due to its poor financial resource. Despite these circumstances, it was possible to detect an extra root canal in the upper premolar. The detection was accomplished thanks to the previous knowledge of dental anatomy by the professional and through the medium of a careful analysis of the initial x-ray image. Once the presence of a root anatomic variation was suspected, the first challenge was the access to the pulp chamber and, consequently, the location of the third root canal. The upper premolars pulp chamber format, traditionally oval-shaped, in this case, presented a "T" design, provided by the presence of the extra root canal.³² This new arrangement of premolars pulp chamber is similar to the one presented by maxillary molars for this reason, they are known as "mini-molars".³³ It was possible to observe, in the present case, the "T" shape formed by the distribution of the root canals in the pulp chamber. The three canals were located with no additional technological resources (e.g. operative microscopy, CBCT, LED light) besides the xray, round burs and manual K files. Nevertheless, due to the unclear limit of the root end in the periapical radiograph, working length was also confirmed by an apical locator, since literature has demonstrated that apical locators has been more accurate in determining root canals length.^{34,35} Furthermore, despite the variety ofadvanced materials,^{8,36} the current case performed a successful endodontic treatment using conventional endodontic instruments and techniques. This fact may contribute to stimulate general dentists and endodontists — that work with limited resources in circumstances such as the ones provided bypublic institutions located in undeveloped countries — to treat dental complex anatomy cases by means of previous training and improvement of anatomy knowledge.

Conclusions

The present study demonstrated that even with limited resources it is possible to perform a successful endodontic treatment in cases of three-rooted maxillary premolar. To achieve this goal, it is mandatory that professionals update their knowledge of dental anatomy variation continuously, in order to properly handle these difficulties, especially in work adverse situations.

References

- 1. Albuquerque MTP, Inojosa IFAJ, Oliveira DP, Nagata JY, Fraga Filho PS, Lins FF. Anatomic variation of mandibular first molar and the importance of effective cleaning: a case report. Dental Press Endod. 2012;2(1):28-32.
- Fabricius L, Dahlén G, Sundqvist G, Happonen RP, Möller AJ. Influence of residual bacteria on periapical tissue healing after chemomechanical treatment and root filling of experimentally infected monkey teeth. Eur J Oral Sci. 2006;114(4):278-85.
- Sakkir N, Thaha KA, Nair MG, Joseph S, Christalin R. Management of dilacerated and S-shaped root canals: an endodontist's challenge. J Clin Diagn Res. 2014;8(6):ZD22-4.
- Mittal S, Kumar T, Mittal S, Sharma J. Mandibular premolars with aberrant canal morphology: An endodontic challenge. J Conserv Dent. 2014;17(5):491-4.
- Karabucak B, Bunes A, Chehoud C, Kohli MR, Setzer F. Prevalence of apical periodontitis in endodontically treated premolars and molars with untreated canal: a cone-beam computed tomography study. J Endod. 2016;42(4):538-41.
- Agarwal M, Trivedi H, Mathur M, Goel D, Mittal S. The radix entomolaris and radix paramolaris: an endodontic challenge. J Contemp Dent Pract. 2014;15(4):496-9.
- Jadhav GR. Endodontic management of a two rooted, three canaled mandibular canine with a fractured instrument. J Conserv Dent. 2014;17(2):192-5.
- 8. Mathew J, Devadathan A, Syriac G, Shamini S. Root canal treatment of a maxillary first premolar with three roots. J Pharm Bioallied Sci. 2015 Aug;7(Suppl 2):S746-8.
- Bulut DG, Kose E, Ozcan G, Sekerci AE, Canger EM, Sisman Y. Evaluation of root morphology and root canal configuration of premolars in the Turkish individuals using cone beam computed tomography. Eur J Dent. 2015;9(4):551-7.
- 10. Ahmad IA, Alenezi MA. Root and root canal morphology of maxillary first premolars: a literature review and clinical considerations. J Endod. 2016;42(6):861-72.
- Carns EJ, Skidmore AE. Configurations and deviations of root canals of maxillary first premolars. Oral Surg Oral Med Oral Pathol. 1973;36(6):880-6.
- Bellizzi R, Hartwell G. Radiographic evaluation of root canal anatomy of in vivo endodontically treated maxillary premolars. J Endod. 1985;11(1):37-9.
- Bürklein S, Heck R, Schäfer E. Evaluation of the root canal anatomy of maxillary and mandibular premolars in a selected german population using cone-beam computed tomographic data. J Endod. 2017;43(9):1448-52.
- Vertucci F, Seelig A, Gillis R. Root canal morphology of the human maxillary second premolar. Oral Surg Oral Med Oral Pathol. 1974;38(3):456-64.
- Pécora JD, Saquy PC, Sousa Neto MD, Woelfel JB. Root form and canal anatomy of maxillary first premolars. Braz Dent J. 1992;2(2):87-94.
- 16. Vertucci FJ, Gegauff A. Root canal morphology of the maxillary first premolar. J Am Dent Assoc. 1979;99(2):194-8.
- Ahmad IA, Al-Jadaa A. Three root canals in the mesiobuccal root of maxillary molars: case reports and literature review. J Endod. 2014;40(12):2087-94.
- Bhardwaj A, Kottoor J, Albequerque DV, Velmurugan N. Morphologic variations in mandibular premolars: a report of three cases. J Contemp Dent Pract. 2014;15(5):646-50.
- Mathew J, Devadathan A, Syriac G, Shamini S. Root canal treatment of a maxillary first premolar with three roots. J Pharm Bioallied Sci. 2015;7(Suppl 2):S746-8.

- 20. Nagmode PS, Patel AV, Satpute AB, Gupta PL. Endodontic management of mandibular first molars with mid mesial canal: a case series. J Conserv Dent. 2017;20(2):137-40.
- Trope M, Elfenbein L, Tronstad L. Mandibular premolars with more than one root canal in different race groups. J Endod. 1986;12(8):343-5.
- 22. Abella F, Teixidó LM, Patel S, Sosa F, Duran-Sindreu F, Roig M. Cone-beam computed tomography analysis of the root canal morphology of maxillary first and second premolars in a Spanish population. J Endod. 2015;41(8):1241-7.
- Martins JNR, Marques D, Francisco H, Caramês J. Gender influence on the number of roots and root canal system configuration in human permanent teeth of a Portuguese subpopulation. Quintessence Int. 2018;49(2):103-11.
- 24. Soares JA, Leonardo RT. Root canal treatment of three-rooted maxillary first and second premolars a case report. Int Endod J. 2003 Oct;36(10):705-10.
- Yashika T, Villegas JC, Kobayashi C, Suda H. Radiographic evaluation of root canal multiplicity in mandibular first premolars. J Endod. 2004 Feb;30(2):73-4.
- Saber SEDM, Ahmed MHM, Obeid M, Ahmed HMA. Root and canal morphology of maxillary premolar teeth in an Egyptian subpopulation using two classification systems: A cone beam computed tomography study. Int Endod J. 2019 Mar;52(3):267-78.
- Alqedairi A, Alfawaz H, Al-Dahman Y, Alnassar F, Al-Jebaly A, Alsubait S. Cone-beam computed tomographic evaluation of root canal morphology of maxillary premolars in a Saudi population. Biomed Res Int. 2018 Aug 15;2018:8170620.
- 28. Patel S, Horner K. The use of cone beam computed tomography in endodontics. Int Endod J. 2009;42(9):755-6.
- Ring J, Ring KC. Rare root canal configuration of mandibular second premolar using cone-beam computed tomographic scanning. J Endod. 2017;43(11):1897-900.
- Ordinola-Zapata R, Bramante CM, Duarte MH, Ramos Fernandes LM, Camargo EJ, de Moraes IG, et al. The influence of cone-beam computed tomography and periapical radiographic evaluation on the assessment of periapical bone destruction in dog's teeth. Oral Surg Oral Med Oral Pathol Oral Radiol Endod. 2011;112(2):272-9.
- Matherne RP, Angelopoulos C, Kulild JC, Tira D. Use of conebeam computed tomography to identify root canal systems in vitro. J Endod. 2008;34(1):87-9.
- 32. Arisu HD, Alacam T. Diagnosis and treatment of three-rooted maxillary premolars. Eur J Dent. 2009;3(1):62-6.
- Mohammadi Z, Shalavi S, Giardino L, Asgary S. Endodontic considerations in three-canalled premolars: a practical update. Iran Endod J. 2016;11(2):134-7.
- 34. Saman RPE, Marin MCC, Frois IM, Cardoso FGR. Localizadores apicais: revisão de literatura. Clipe Odonto. 2016;8(1):51-7.
- Fathi Z, Rahimi S, Tavakoli R, Amini M. A Three-rooted mandibular second premolar: a case report. J Dent Res Dent Clin Dent Prospects. 2014;8(3):184-6.
- Dudeja PG, Dudeja KK, Garg A, Srivastava D, Grover S. Management of a previously treated, calcified, and dilacerated maxillary lateral incisor: a combined nonsurgical/surgical approach assisted by cone-beam computed tomography. J Endod. 2016;42(6):984-8.