79

Diagnosis, planning and treatment of opaque dental enamel spots: case report and 4 years follow-up

Márcio Grama Hoeppner¹ Gláucia Tazima² Fabio Martins Salomão³ Adrieli Burey⁴ Paulo Eduardo Damasceno Melo⁵

- Universidade Estadual de Londrina, Departamento de Dentística
 Operatória (Londrina/PR, Brazil).
- Specialist in Restorative Dentistry, Universidade Estadual de Londrina (Londrina / PR. Brazil).
- PhD in Dentistry, Universidade Estadual Paulista, Faculdade de Odontologia de Araçatuba (Araçatuba/SP, Brazil).
- Master in Dentistry, Universidade Estadual de Londrina
 (Londrina / PR. Brazil).
- PhD in Medical Sciences, Santa Casa de São Paulo, Faculdade de Ciências Médicas (São Paulo/SP, Brazil).

Abstract: The demand for aesthetic dental treatments is increasing. The aim of this paper is to present a case report and discuss the treatment performed to solve the problem of color alteration in teeth with deep, opaque

and well defined spots. It can be concluded that tooth bleaching, followed by mechanical removal of the opaque areas and restoration with composite resin, by the stratified technique, was a conduct with immediate res-

oluteness for solving the complaints of the patient and longitudinally proven after 4 years follow-up. **Keywords:** Dental enamel hypoplasia. Esthetics, dental. Composite resins. Dental restoration, permanent.

How to cite: Hoeppner MG, Tazima G, Salomão FM, Burey A, Melo PED. Diagnosis, planning and treatment of opaque dental enamel spots: case report and 4 years follow-up. J Clin Dent Res. 2016 Oct-Dec;13(4):79-87.

Submitted: October 14, 2015 - Revised and accepted: November 16, 2016.

DOI: http://dx.doi.org/10.14436/2447-911x.13.4.79-87.oar

Contact address: Márcio Grama Hoeppner

Rua Pernambuco, 540, Centro - CEP: 86.020-120 - Londrina/PR, Brasil - E-mail: hoeppner@uel.br

- » The authors report no commercial, proprietary or financial interest in the products or companies described in this article.
- » Patients displayed in this article previously approved the use of their facial and intraoral photographs.

Considering that the aesthetics values are subjective, the conditions presented by the smile have strong appeal in the initial interpersonal contacts. ^{1,2} To meet a personal need and driven by the media, the number of patients seeking specialized dental care to solve problems related to the color, shape, size and positioning of the teeth in the dental arches is increasing.

The formation of dental enamel involves a sequence of organized and interrelated mechanisms. Hereditary disorders, systemic and local, during the organic matrix secretion phase may result in a partial or total quantitative problem of the dental enamel, characteristic of enamel hypoplasia; 3,4 while the involvement of the maturation/mineralization of the organic matrix previously deposited, due to environmental factors, compromises the color and translucency of the enamel, denominated enamel opacity.^{3,5} Clinically, compromised enamel by diffuse opacity is represented by white patches without definition of delimitation. The demarcated opacity is characterized by well-defined white, yellowish or brown areas.^{6,7} The clinical alterations diagnosed and the affected area of the dental enamel depend on the intensity, extent and the moment of the aggression.

Due to the similarity of the clinical characteristics and because they do not occur in isolation, the differential diagnosis of these changes requires careful anamnesis. The proposed treatment depends on the intensity of the changes evidenced on the dental enamel surface, whether in relation to the contour, color, texture, gloss, presence of cavitated areas and sensitivity. Thus, it can vary between conservative procedures, such as topical application of fluoride or desensitizers; conservative invasive procedures that propose the removal of compromised dental

enamel, without clinically altering the superficial contour, such as enamel microabrasion;^{9,10,11} and non-conservative invasive procedures that propose the removal of compromised dental enamel and its replacement with restorative material, directly or indirectly.^{12,13,14,15}

Considering the results observed in the 4 year proservation, the present work has the objective of reporting and discussing the restorative treatment performed to solve the aesthetic problem of teeth with deep and well delimited opaque white spots, diagnosed as enamel hypoplasia.

CASE REPORT

A 26-year-old female patient sought treatment for aesthetic reasons, with the main complaint being the color of the teeth and the white patches present, with greater intensity, in the middle and incisal thirds of the teeth 11, 21 and 31.

After anamnesis, extra and intrabucal clinical examination, it was observed: 1) white, opaque, diffuse and also delimited spots on the upper and lower incisor, canines and premolars teeth, opacity characteristics of the enamel; 2) a slight alteration of the superficial texture in the cervical bucal third of the canine and upper premolar teeth, indicative of hypoplasia; 3) gingival inflammation, recession of the gingival tissue in the vestibular face of the lower central incisor teeth and exposure of the root surface to the buccal environment, however, without abrasion, caries or reports of sensitivity by the patient, and 4) right unilateral crossbite and absence of vertical trespasse (Fig 1). The patient reported breathing through her mouth, dry mouth feeling and, consequently, licking her lips to keep them moist. With the assistance of a speech and language pathologist, we also observed lowered positioning of the tongue in resting position, flaccid tongue with dental marks on the lateral borders and distortion in the fricative phoneme /s/.

80

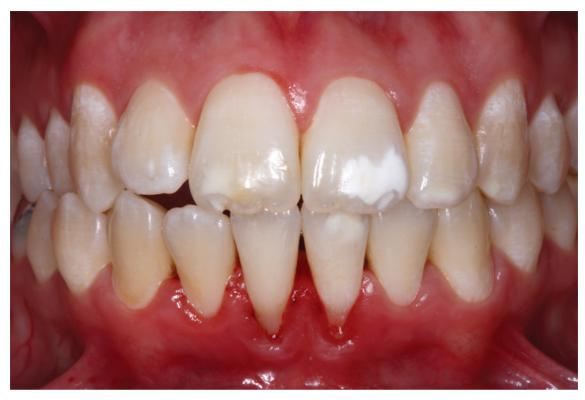

Figure 1: Initial clinical condition, frontal view in occlusion.

In order to evaluate the extent and opacity degree of the enamel spots and to assist in the treatment planning, the light emitting tip of a photo curing device based on a halogen lamp was placed on the palatal surface of the incisors (Fig 2).

In view of the clinical picture, it was proposed: 1°) scaling and polishing of the root and crow, orientation and motivation regarding oral hygiene, with emphasis on dental brushing technique; 2°) tooth whitening with 38% hydrogen peroxide, used in the in-office technique, and

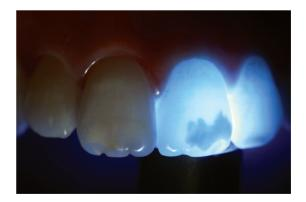

Figure 2: Assessment of the degree of impairment of tooth enamel 21.

 3°) mechanical removal of opaque areas on teeth 11, 21 and 31, and restoration with composite resin.

After the basic periodontal therapy, two tooth whitening sessions were performed by the in-of-fice technique, with a 38% hydrogen peroxide gel (Opalescence Boost PF, Ultradent Products Inc.), with an interval of one week between the sessions. According to the technique recommended by the manufacturer, teeth prophylaxis was first performed with paste obtained from the mixture of pumice and water, with the aid of a rubber cup (Viking, KG Sorensen, Ind. And Com. Ltda), at low-speed. Next, an intrabucal device was placed to retract lips,

tongue and expose dental arches (ArcFlex, FGM Dental Products). As a safety measure, the eyes of the operator, assistant and patient were protected with glasses (Uvex 140MM, USA). The marginal gingival tissue and the cervical region of the teeth were also protected with a photopolymerizable resin (OpalDam, Ultradent Products Inc.). The bleaching gel remained on the vestibular surface of the teeth for 30 minutes (Fig 3), uninterruptedly, when it was then removed with the aid of a disposable suction device. The teeth were then washed with a water jet, applied in the cervico-incisal direction, and the gingival protection was removed with a double exploratory probe number 5 (Duflex SS White).

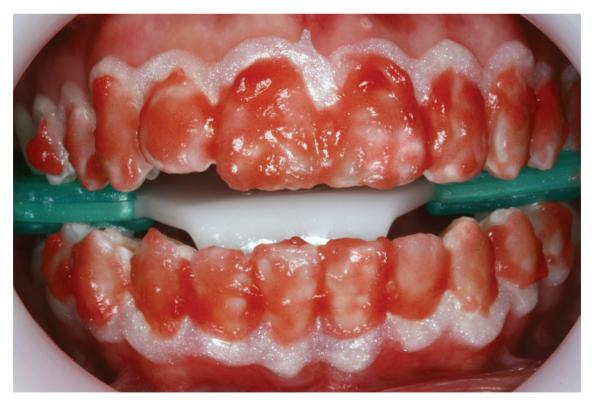

Figure 3: 38% hydrogen peroxide bleaching gel application.

Fifteen days after the second bleaching session, the restorative stage began. Considering the extension of the areas to be restored, a nano-particulate restorative system was used, with resins composed of different degrees of opacity and translucency (Filtek Z350 XT, 3M ESPE). The colors were selected from the realization of provisional restorations (restorative test), prior to the mechanical preparation.

After anesthesia and isolation of the operative field with rubber dam, the opaque dental enamel area of tooth 21 was removed with the aid of a spherical diamond tip (FG 1013, KG Sorensen, Ind. & Com. Ltda), in high-speed, under

refrigeration with air and water spray. Subsequently, the cavity was moistened for evaluation of the optical quality of the remaining substrate (Fig 4).

After preparation, the enamel and dentin substrates were conditioned with 37% phosphoric acid (Condac, FGM Dental Products) for 30 and 15 seconds, respectively. The conditioner was removed with water jet (Fig 5A) and the area was air-jet dried. Then, the Adper Single Bond adhesive system (3M ESPE) (Fig 5B) was applied and photopolymerized with a halogen lamp unit (Ultralux, Dabi Atlante), with a power of 600mW/cm², for 10 seconds.

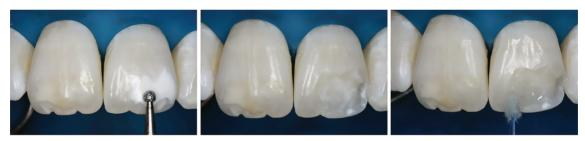

Figure 4: Mechanical removal of stain and hydration for clinical evaluation of the remaining substrate.

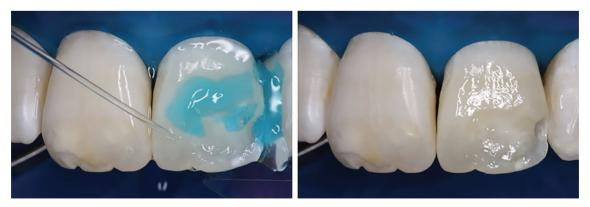

Figure 5: Removal of the conditioning agent and adhesive system applied.

In the same session, the restoration with a diamond tip (3195 F, KG Sorensen, Ind. And Com. Ltda) was carried out in a high-speed and abrasive disc in low-speed (Sof -Lex Pop-On, 3M ESPE). In the following session, the polishing was carried out with impregnated silicone cups (Jiffy, Ultradent Products Inc.) and a flexible felt disc (Diamond Flex Felts, FGM) impregnated with aluminum oxide (Diamond R, FGM). Subsequently, teeth 11 and 31 were also

84

restored following the same clinical protocol (Fig 7).

After the restorative dental treatment to solve the main complaint reported by the patient at the first consultation, she was advised on the need for periodontal and orthodontic dental treatment. Because she reported breathing through her mouth, she was also advised of the need to be evaluated by other health professionals, such as otorhinolaryngologist, speech therapist and physiotherapist.

4 years following clinical proservation, the maintenance of the result obtained by the restorative treatment was verified. Similarly, restoration of periodontal health after frenectomy surgery followed by free gingival grafting to increase the keratinized gingiva area in the region of the lower central incisors (Figs 8A and B). However, the patient reported that she did not seek evaluation from other health professionals, as directed.

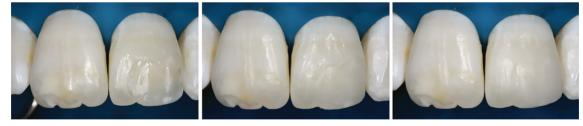

Figure 6: Insertion of composite resin increments: Dentin, Enamel and Translucent.

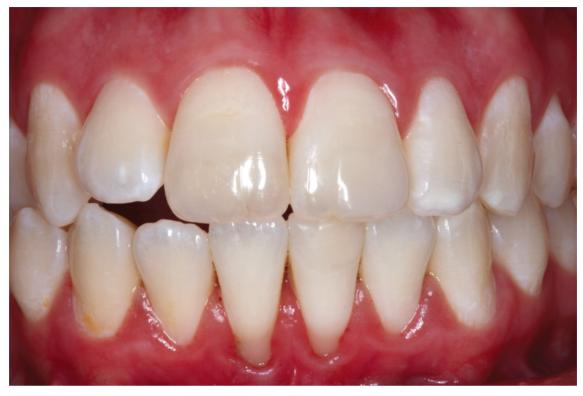

 $\textbf{Figure 7:} \ Immediate \ final \ clinical \ condition \ after \ finishing \ and \ polishing \ of \ the \ restorations, \ frontal \ view.$

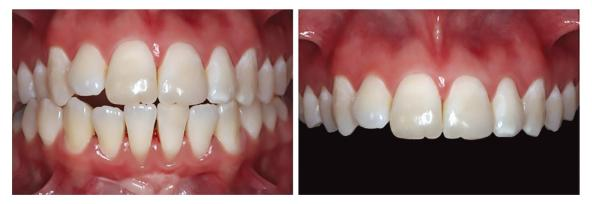

Figure 8: Final clinical condition, frontal view and after 4 years of proservation.

In the reported clinical case, the option for the direct restorative treatment with composite resin of teeth 11, 21 and 31 considered: 1) the need reported by the patient and 2) the degree of enamel impairment, both at the surface and in depth. The aesthetic result observed after clinical proservation of 4 years is indicative of the success of the proposed treatment.

Hypoplasia, commonly do not present functional dental problems, except for more severe cases. The aesthetic restorative treatment, when indicated, is to minimize the psychosocial effects that the clinical alterations in the enamel can cause in the patient.16

For planning the treatment to be performed, as relevant as diagnosing the etiology of the spots, it is necessary to assess the extent of the compromised tooth enamel, mainly in depth. For this purpose, the transillumination method was used with the aid of a halogen light curing device. Well delimited areas and little diffusion of light are suggestive of deep spotting in the tooth enamel. Bleaching with peroxides, microabrasion with acidic and abrasive products, and restorations with direct or indirect aesthetic materials are the options of treatment of enamel with spots. 12,16,17

The indication of microabrasion is restricted to the removal of superficial spots on the tooth enamel. For deeper stains, such as those diagnosed on teeth 11, 21 and 31, it is necessary to use a more invasive technique, with mechanical removal of the affected area and restoration with composite resin or ceramic laminate. 11 In a patient with inadequate lip sealing, microabrasion is also contraindicated. In this clinical condition, exposed to air, the teeth tend to dehydrate more easily and there is no formation of the moistened film that covers the enamel. Thus, areas with color changes become more

evident, which may characterize the failure of the procedure. 17,18,11

Tooth whitening with 38% hydrogen peroxide was performed to minimize the polychromatism of the teeth before restorations were performed. The option for the in-office technique considered the practicality of the technique, the desired result and the Fact that the patient is a mouth or mixed breather.

Restoration of tooth 21 was performed 15 days after the second bleaching session. The interval between sessions was necessary because: 1) the color diagnosed, immediately after bleaching, does not represent the actual color observed after the rehydration of the teeth. Clinically, this means that the color selection of cosmetic restorative material should wait for the color stabilization of the bleached teeth; 2) the presence of remaining free radicals (nascent oxygen) may compromise the longevity of adhesive restorations. 19,20,21,22

The preparation was restricted to the mechanical removal of the opaque spots. Considering the difference in light refraction and reflection in the dry and hydrated dental structure, 23,24 the evaluation of the amount of worn tissue, in relation to the desired aesthetic result, was made after the cavity was wetted.

The choice of a composite nano-particulate resin with different degrees of translucency and opacity, used in the direct and stratified technique, allows restorations with excellent aesthetics and acceptable clinical longevity to be performed at a lower cost than indirect aesthetic procedures. 16,25 Another favorable factor for the longevity of the treatment performed is the verification of the adhesive technique in the dental enamel.

In the restorative technique, the finishing and polishing of the restorations increase the smoothness and surface gloss of the composite resin, minimize the likelihood of retention of

86

plaque on the restorative material and, consequently, its degradation. In the same way, they contribute to the longitudinal maintenance of the aesthetic results achieved.^{26,27}

After the frenectomy procedure, the option for periodontal surgery of the free gingival graft was due to the low amount of donor tissue in the area adjacent to the recession.²⁸ The procedure, in addition to minimizing the likelihood of recurrence, optimized aesthetics and increased the range of keratinized gingiva.²⁹

All stages of the treatment: diagnosis, planning and clinical execution were essential for the restoration of aesthetics, social reintegration and health promotion of the patient. So

relevant is also the understanding that, as a health professional, the orientation and referral of the patient to professionals from other areas is an integral part of the daily routine of the dental surgeon.

CONCLUSION

From the clinical evaluation of the extent and depth, it is possible to select the most appropriate form for the treatment of the hypoplastic changes of the dental enamel. Regarding the planned, performed and reported treatment, we can conclude that, in addition to the immediate satisfactory resolution to the patient, it demonstrated longevity of the results after 4 years of proservation.

References:

- Samorodnitzky-Naveh GR, Geiger SB, Levin L. Patients' satisfaction with dental esthetics. J Am Dent Assoc. 2007 June;138(6):805-8.
- Sheoran N, Garg S, Demle SG, Dhindsa A, Opal S, Gupta S. Esthetic management of developmental enamel opacities in young permanent maxillary incisors with two microabrasion techniques—a split mouth study. J Esthet Restor Dent. 2014 Sept-Oct; 26(5):345-52.
- Clarkson J. Review of terminology, classifications and indices of developmental defects of enamel. Adv Dent Res. 1989 Sept;3(2):104-9.
- 4. Rajendran R, Sivapathasundharam B. Shafer's Textbook of Oral Pathology. 6th ed. Noida: Elsevier; 2009.
- Neville BW, Damm DD, Allen JE, Bouquot JE. Anomalias dos dentes. In: Neville BW, Damm DD, Allen JE, Bouquot J, editores. Patologia oral e maxilofacial. Rio de Janeiro: Guanabara Koogan; 1998. cap. 2, p. 43-92.
- Suckling GW, Nelson DCA, Patel MJ. Macroscopic and scanning electron microscopic appearance and hardness values of developmental defects in human permanent tooth enamel. Adv Dent Res. 1989 Sept;3(2):219-33.
- Waes H van, Stockli PW. Patologia dentária em crianças. In: Waes H van, Stockli PW. Odontopediatria. São Paulo: Artmed: 2002.
- McDonald RE. Alterações no desenvolvimento dos dentes e maxilares. In: Odontopediatria. 2ª ed. Rio de Janeiro: Guanabara Koogan; 1977. cap. 4, p. 40-63.
- Sundfeld RH, Rahal V, Croll TP, De Aalexandre RS, Briso AL. Enamel microabrasion followed by dental bleaching for patients after orthodontic treatment—case reports. J Esthet Restor Dent. 2007;19(2): 71-7. Discussion 78.
- Pontes DG, Correa KM, Cohen-Carneiro F. Re-establishing esthetics of fluorosisstained teeth using enamel microabrasion and dental bleaching techniques. Eur J Esthet Dent. 2012 Summer:7(2):130-7.
- Pini NI, Sundfeld-Neto D, Aguiar FH, Sundfeld RH, Martins LR, Lovadino JR, Lima DA. Enamel microabrasion: an overview of clinical and scientific considerations. World J Clin Cases. 2015 Jan 16;3(1):34-41.
- Khatri A, Nandlal B. An indirect veneer technique for simple and esthetic treatment of anterior hypoplastic teeth. Contemp Clin Dent. 2010 Oct;1(4):288-90.
- Zorba YO, Bayindir YZ, Baruindir YZ, Barutcugil C. Direct laminate veneers with resin composites: two cases reports with five-year follow-ups. J Contemp Dent Pract. 2010 July 1-11(4):F056-62
- Bernardon JK, Gondo R, Baratieri LN. Minimally invasive restorative treatment of hypoplastic enamel in anterior teeth. Am J Esthet Dent. 2011;1(1):2-13.

- Reston EG, Corba DV, Ruschel K, Tovo MF, Barbosa AN. Conservative approach for esthetic treatment of enamel hypoplasia. Oper Dent. 2011 May-Jun;36(3):340-3.
- Carvalho LD, Bernardon JK, Bruzi G, Andrada MA, Vieira LC. Hipoplastic enamel treatment in permanent anterior teeth of a child. Oper Dent. 2013 July-Aug-38/41:363-8
- Sundfeld RH, Franco LM, Gonçalves RS, Alexandre RS, Machado LS, Sundfeld Neto D. Accomplishing esthetics using enamel microabrasion and bleaching-a case report. Oper Dent. 2014 May-June;39(3):223-7.
- Sundfeld RH, Croll TP, Briso AL, Alexandre RS, Sundfeld Neto D. Considerations about enamel microabrasion after 18 years. Am J Dent. 2007 Apr;20(2):67-72.
- McGuckin RS, Thurmond BA, Osovitz S. Enamel shear bond strengths after vital bleaching. Am J Dent. 1992 Aug;5(4):216-22.
- 20. Ben-Amar A, Liberman R, Gorfil C, Bernstein Y. Effect of mouthguard bleaching on enamel surface. Am J Dent. 1995 Feb;8(1):29-32.
- Josey AL, Meyers IA, Romanuk K, Symons AL. The effect of a vital bleaching technique on enamel surface morphology and the bonding of composite resin to enamel. J Oral Rehabil. 1996 Apr;23(4):244-50.
- Attin T, Hannin C, Wiegand A, Attin R. Effect of bleaching on restorative materials and restorations - a systematic review. Dent Mater. 2004 Nov;20(9):852-61.
- Villarroel M, Fahl N, Sousa AM, Oliveira OB Jr. Direct esthetic restorations based on translucency and opacity of composite resins. J Esthet Restor Dent. 2011 Apr;23(2):73-87.
- Schmeling M, Andrada MA, Maia HP, Araújo EM. Translucency of value resin composites used to replace enamel in stratified composite restoration techniques. J Esthet Restor Dent. 2012 Feb;24(1):53-8.
- Pontons-Melo JC, Furuse AY, Mondelli J. A direct composite resin stratification techinique for restauration of the smile. Quintessence Int. 2011 Mar;42(3):205-11.
- Delgado AJ, Ritter AV, Donovan TE, Ziemiecki T, Heymann HO. Effect of finishing techniques of the marginal integrity of resin-based composite and resin-modified glass ionomer restoration. J Esthet Restor Dent. 2015 July;27(4):184-93.
- Ramirez-Molina R, Kaplan AE. Influence of polishing protocolo n flexural properties of several dental composite resins. Acta Odontol Latinoam. 2015 Apr;28(1):64-71.
- 28. Lindhe J, Karring T, Lang NP. Tratado de periodontia clínica e implantologia oral. 4ª ed. Rio de Janeiro: Guanabara Koogan; 2005.
- Neiva TGG, Ferreira DCD, Maia BGF, Blatt M, Nogueira Filho GR, Tunes UR. Técnica de frenectomia associada a enxerto de mucosa mastigatória: relato de caso clínico. Rev Dental Press Periodontia Implantol. 2008 Jan-Mar;2(1):31-6.